

Slides

1. Melanoma on the foot-patient died from it
2. Acne with scarring
3. Shingles
4. Molescum-if on face could mean an immune system problem
5. Warts
6. Warts in immunosuppressed patient
7. Psoriasis
8. Psoriasis partially treated
9. Tinea on hand and fungal infection on nails
10. Tinea(ringworm)
11. Keloid
12. Spontaneous keloids
13. Allergic contact dermatitis-(punch biopsy and used bacitracin)
14. Allergic reaction to tattoo pigment
15. Question of skin cancer
16. Question of skin cancer-probably squamous
17. Seborrhic Keratosis-age growths seen all over back usually
18. Seborrhic Keratosis-pink papule on slide(blister-like) is a Basal cell carcinoma
19. Classic Basal cell carcinoma
20. Louse
21. Nits
22. Scabies mite
23. Scabies on hand
24. Scabies burrough-looks like line of blisters
25. Infection-usually staph or strep
26. Eczematous dermatitis-do not tattoo over this
27. Folliculitis- do not tattoo over this
28. Keratosis Pilaris-dry skin can tattoo over this
29. Herpes on the face
30. Psoriasis on elbow of tattoo
31. Koebner Phenomena-psoriasis that breaks out at site of trauma on skin like a tattoo
32. Warts
33. Allergic reaction to red pigment(ink)
34. Allergic reaction to red pigment(ink)
35. Allergic reaction to red pigment(ink)
36. Allergic reaction to red pigment(ink)-bad technique also
37. Allergic reaction to yellow on nipples and chest
38. Allergic reaction to red pigment(ink)- triggered exacerbation of lupus in this patient

- 39. Granuloma with green ink
- 40. Pre-laser
- 41. Post-laser

Test slides:

Question #1-slide #1-melanoma on foot

Question #2-slide #18-basal cell carcinoma

Question #3-slide #3-shingles

Question #4-slide #32-warts

Question #5-slide #37-photosensitive reaction to yellow ink

Rest of questions do not pertain to slides. Must get a 70 or better to pass

Test answer key:

- 1. B
- 2. A
- 3. D
- 4. A
- 5. D
- 6. A
- 7. D
- 8. D
- 9. D
- 10. B
- 11. A
- 12. C
- 13. C

- 14. A
- 15. D
- 16. C
- 17. C
- 18. D
- 19. C
- 20. B



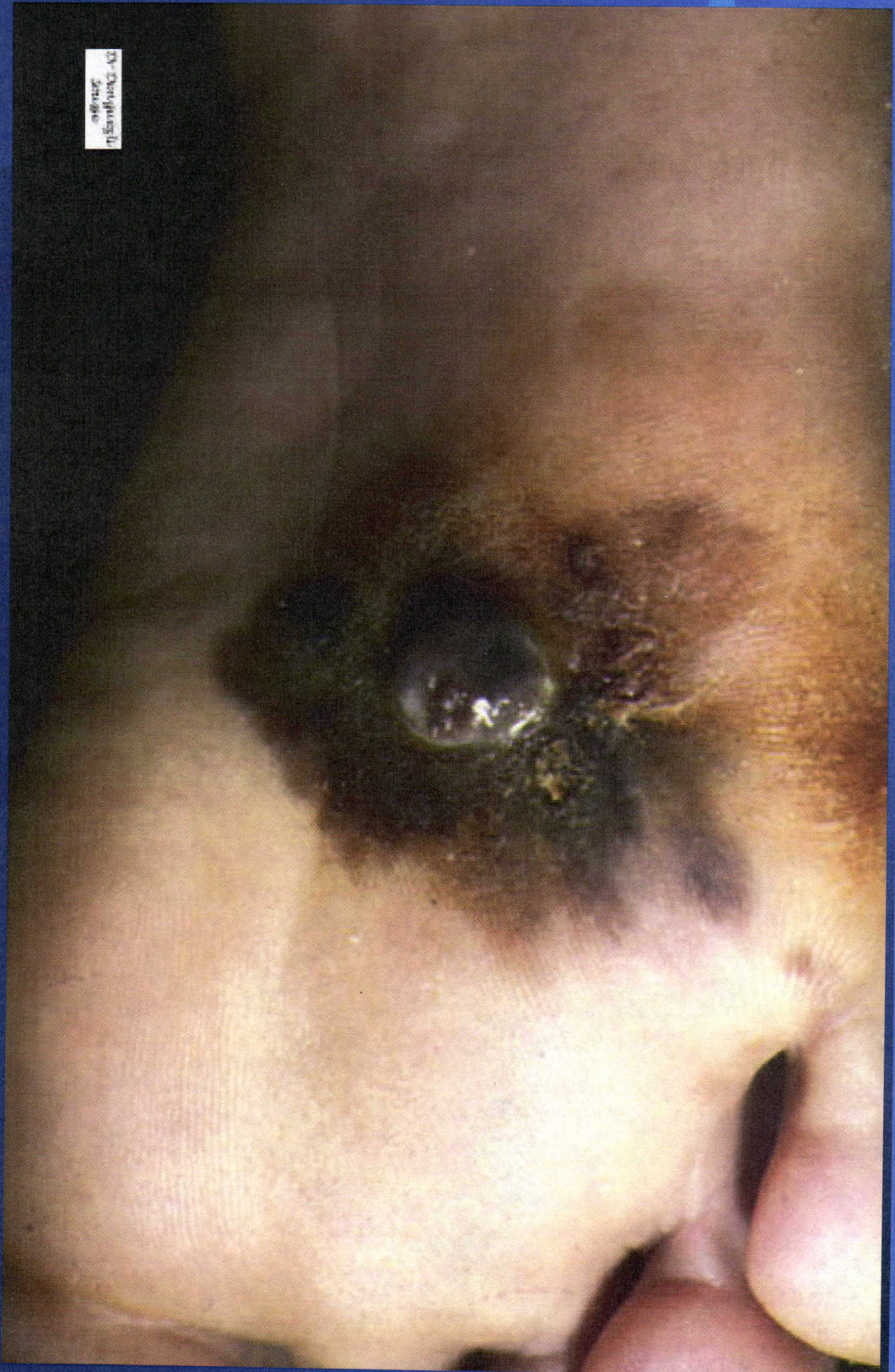

Dr. Douglas H. Jorgensen



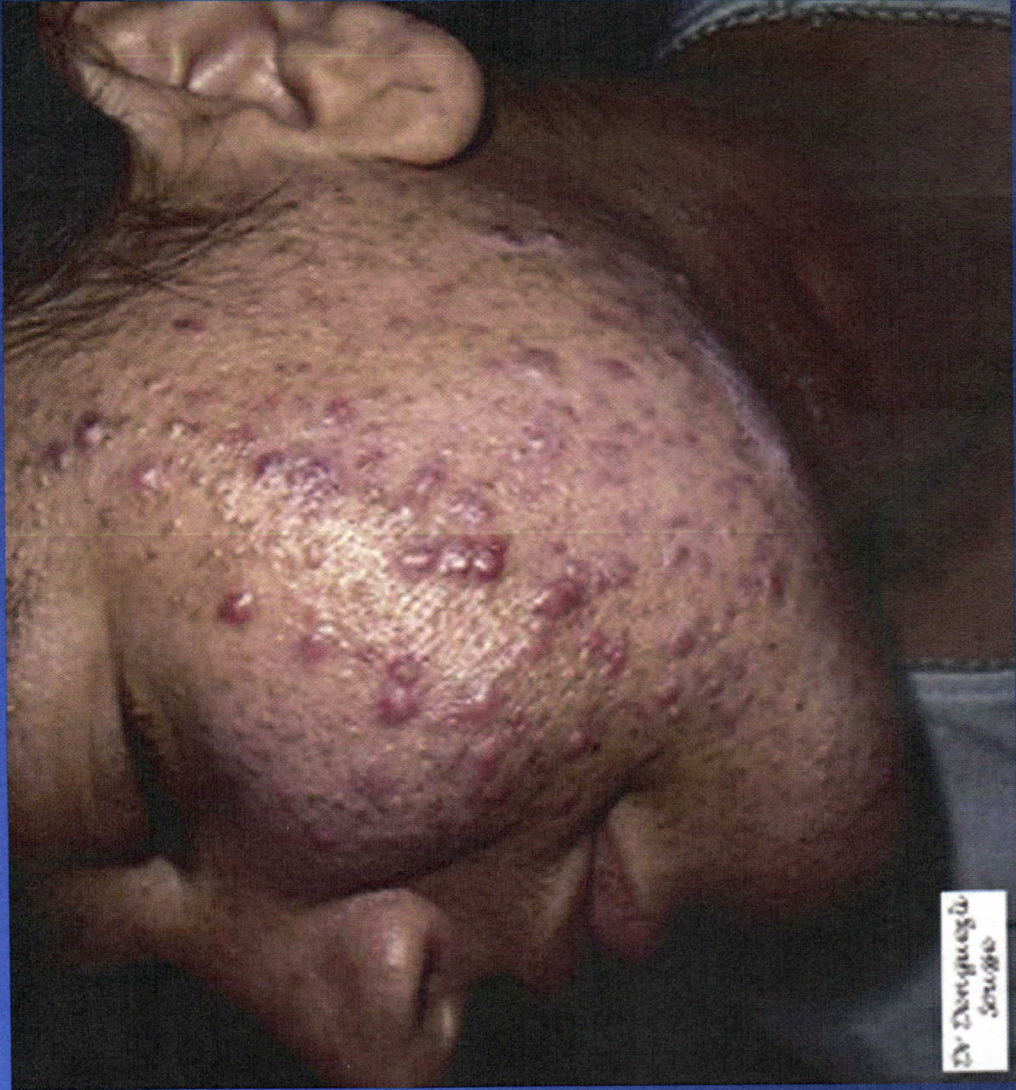

Dr. Domingos
Santos

DOIA

(c) University Erlangen,
Department of Dermatology



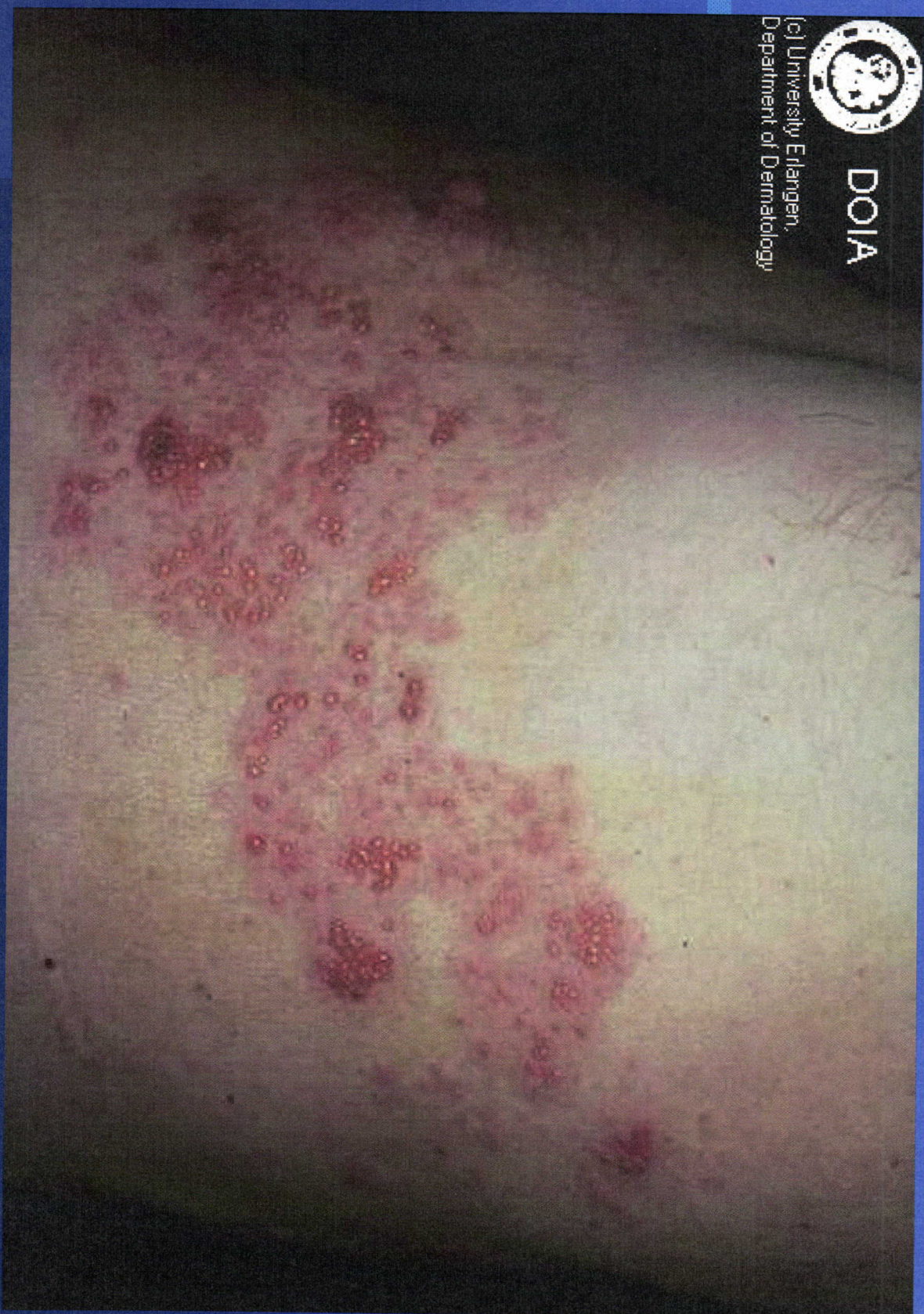

Dr. Thompson
J. 2000







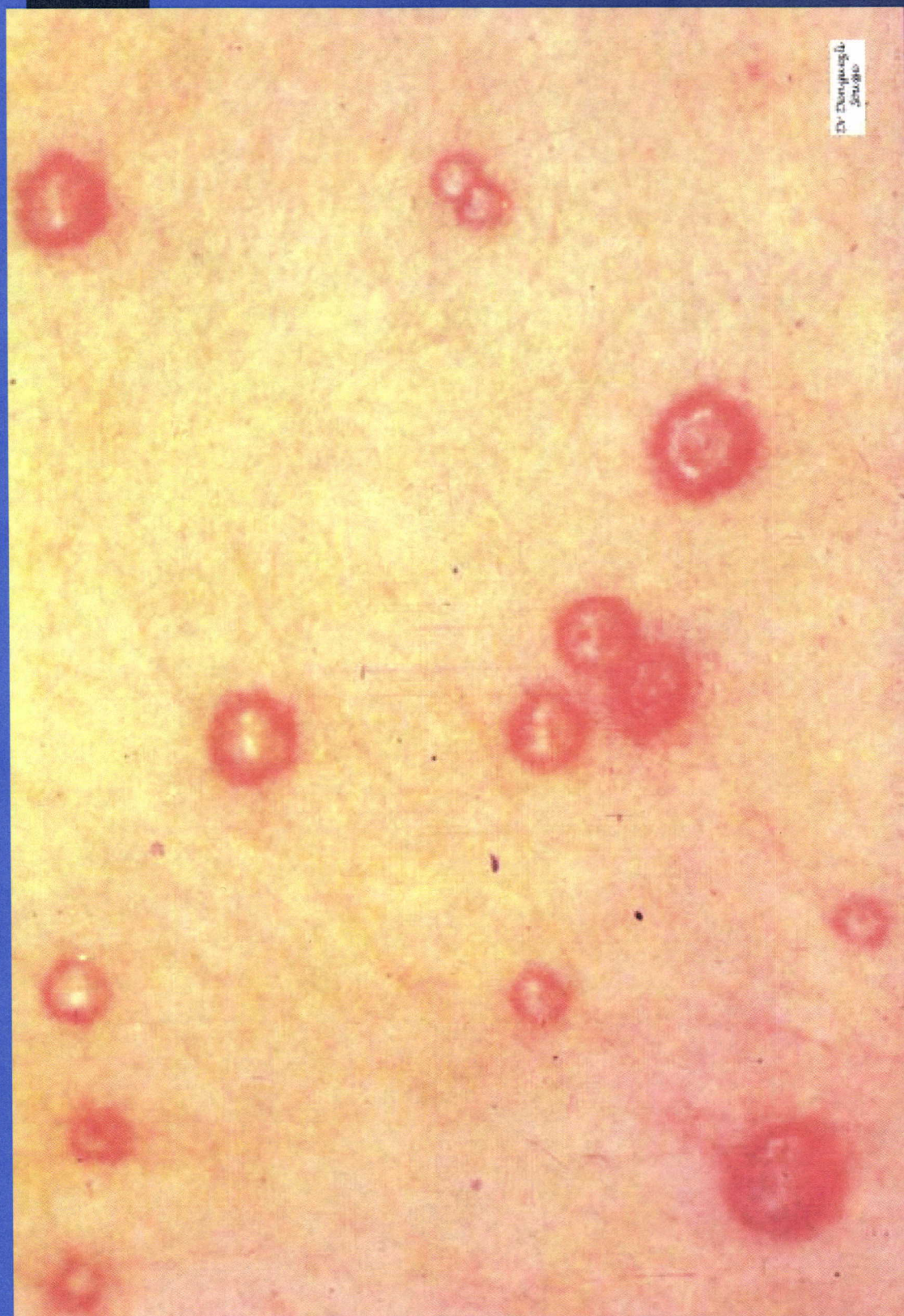

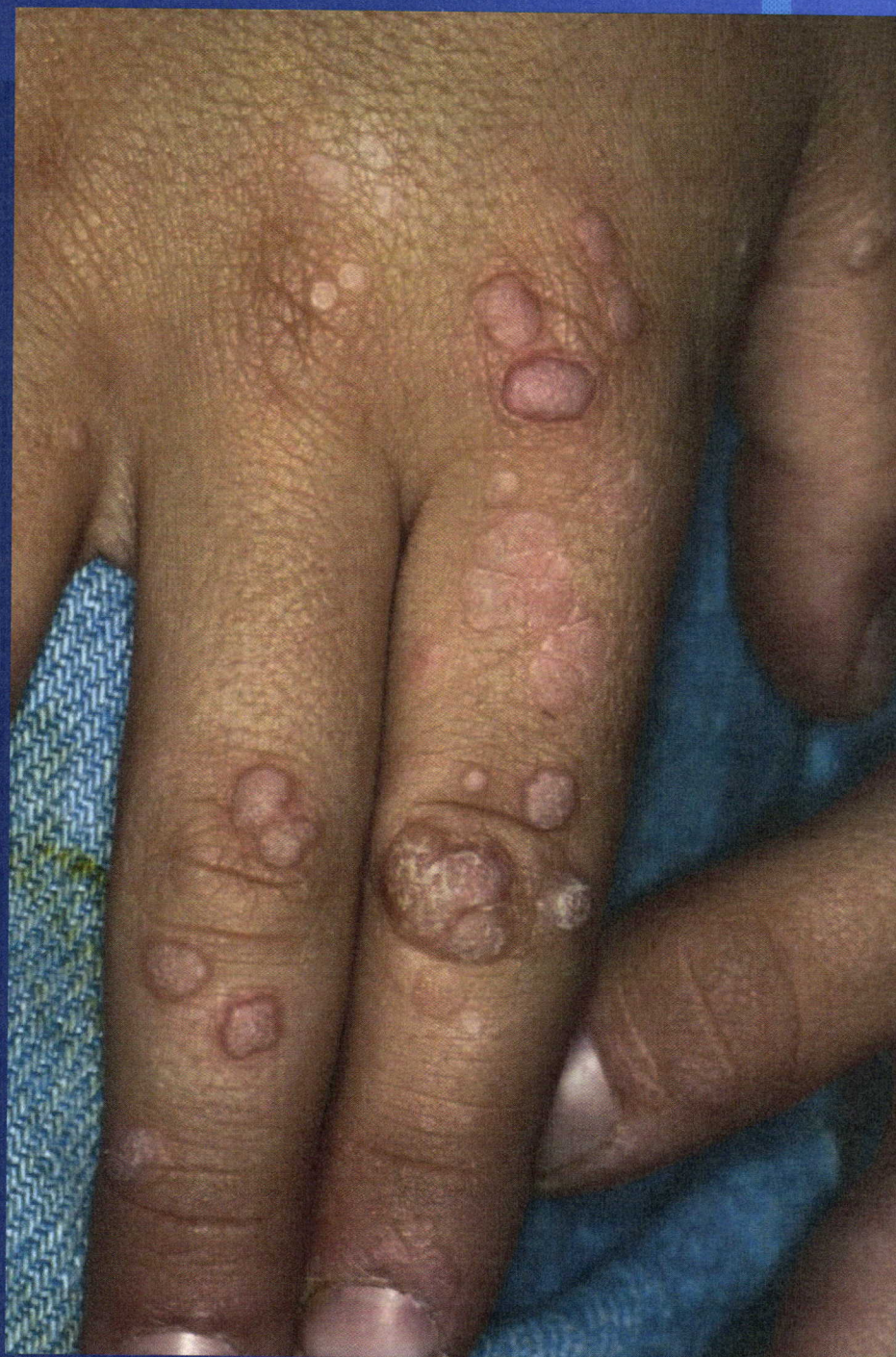

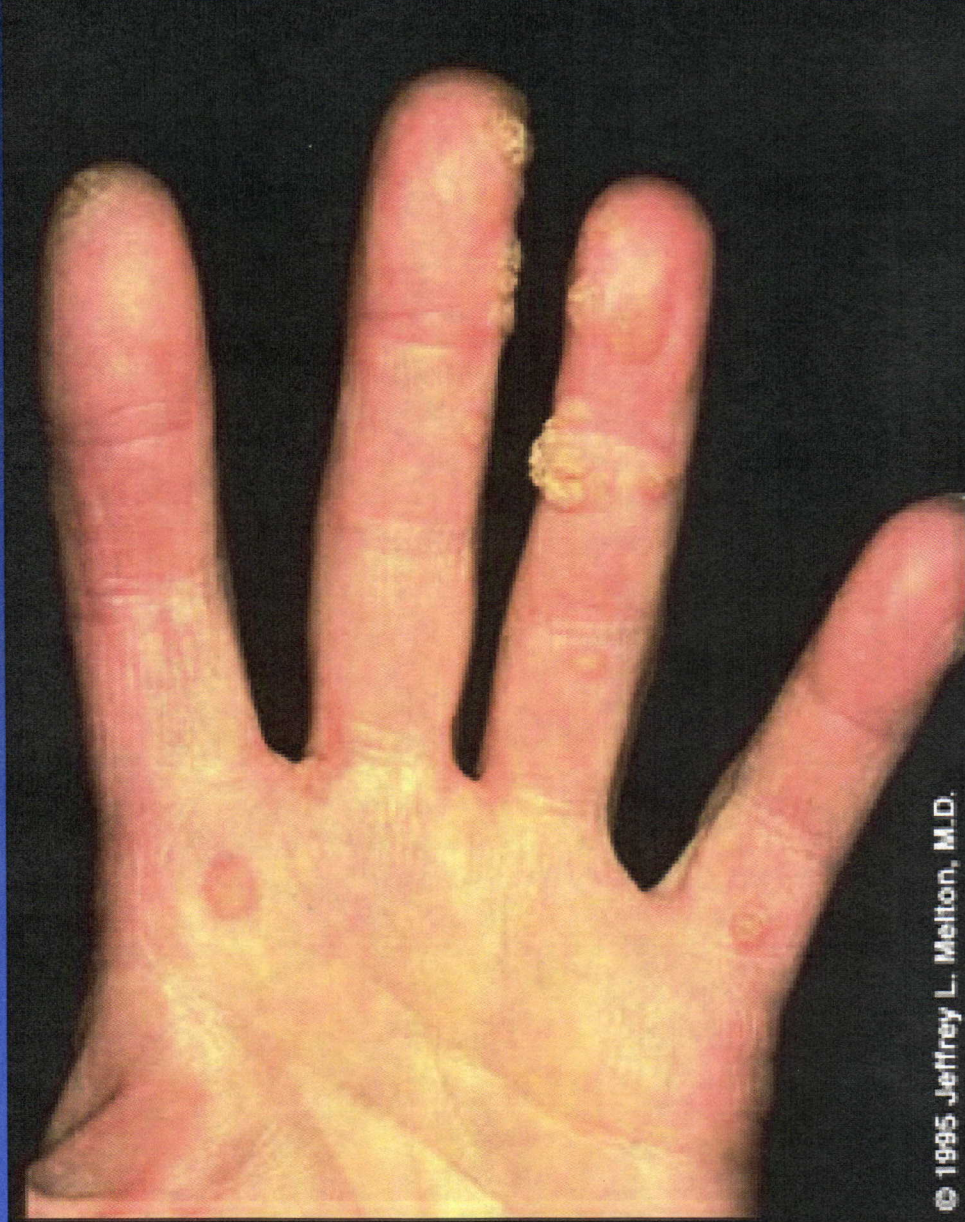

© 1995 Jeffrey L. Melton, M.D.





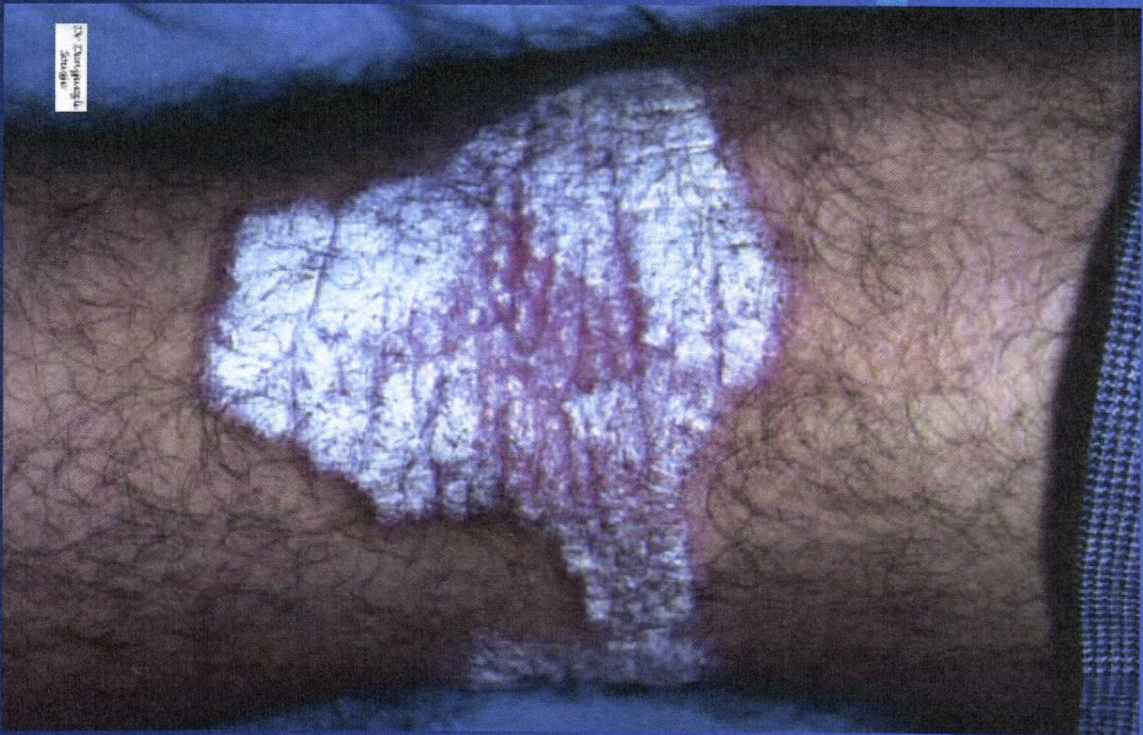

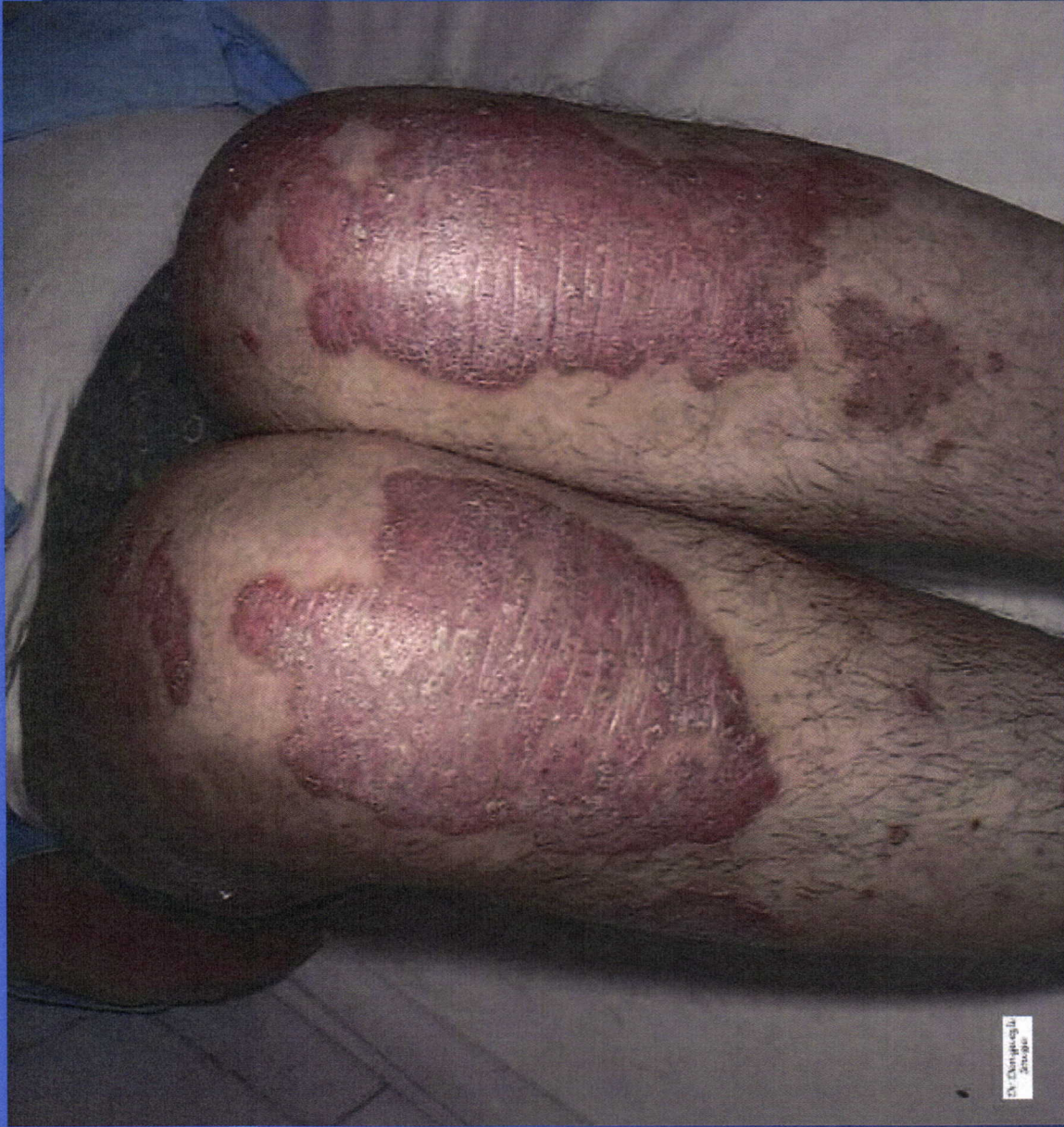

Dr. Chiriacu
2009/04/04





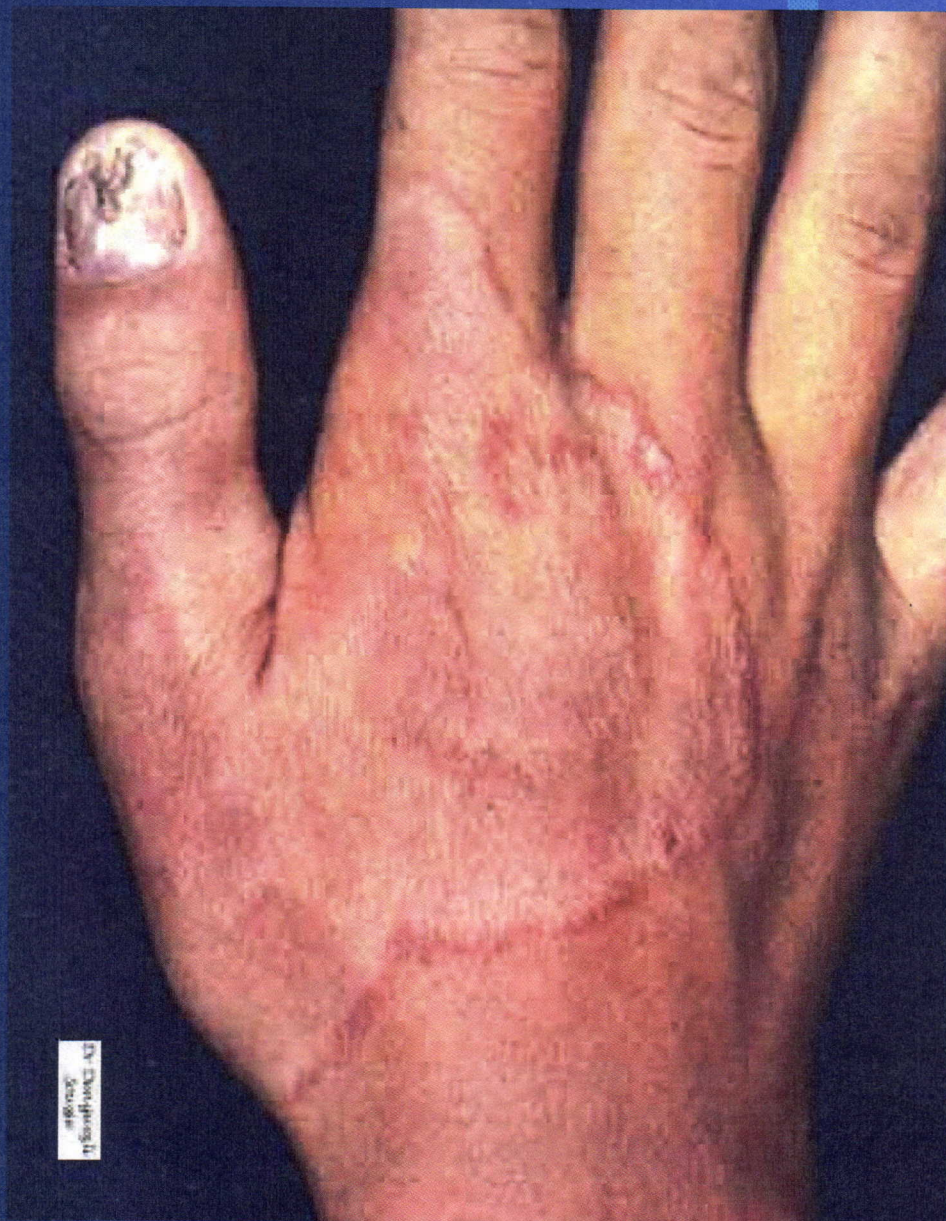

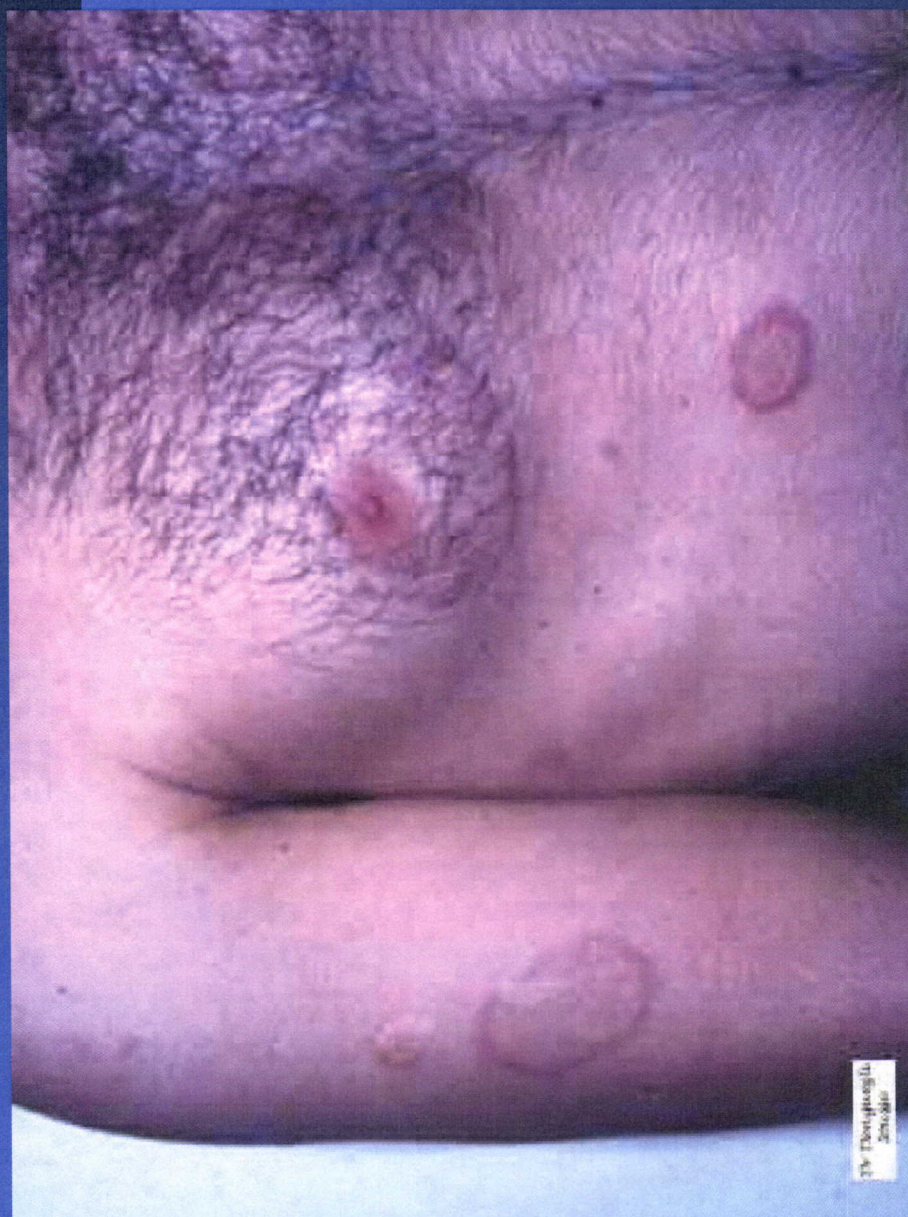

Dr. Thompson
2/20/00



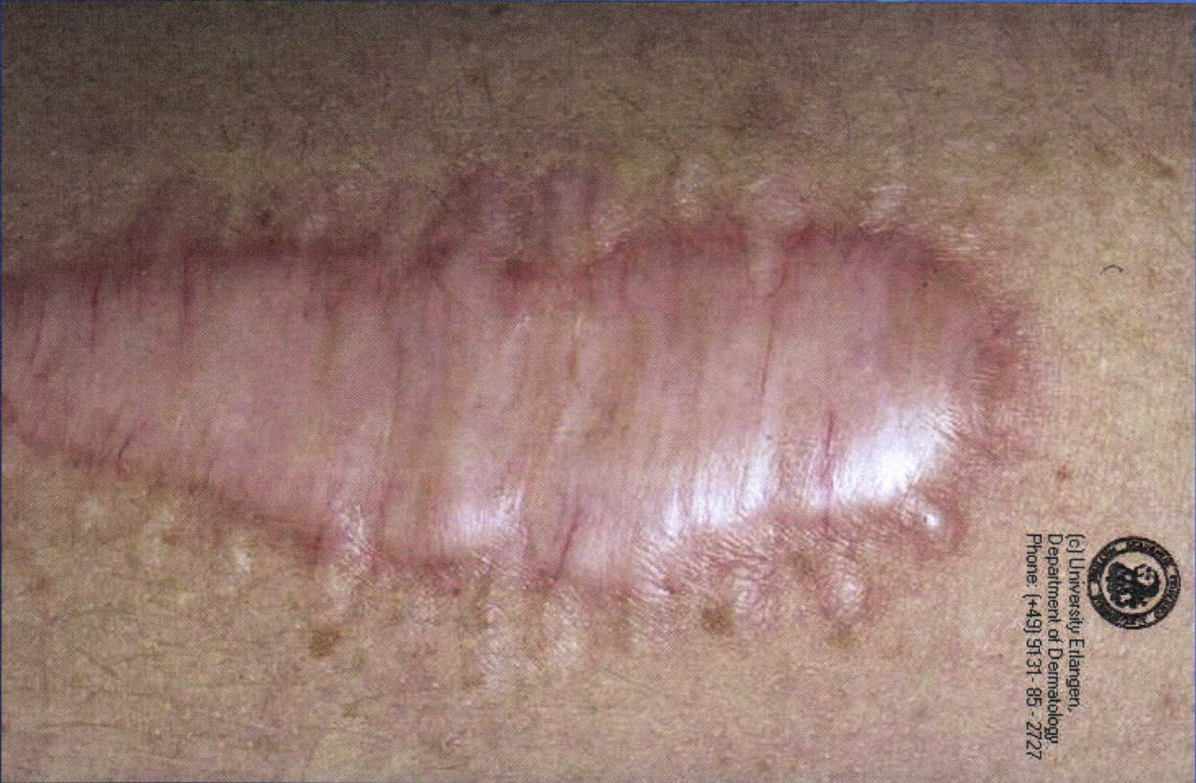

(c) University Erlangen,
Department of Dermatology,
Phone: (+49) 91 31-85-2727



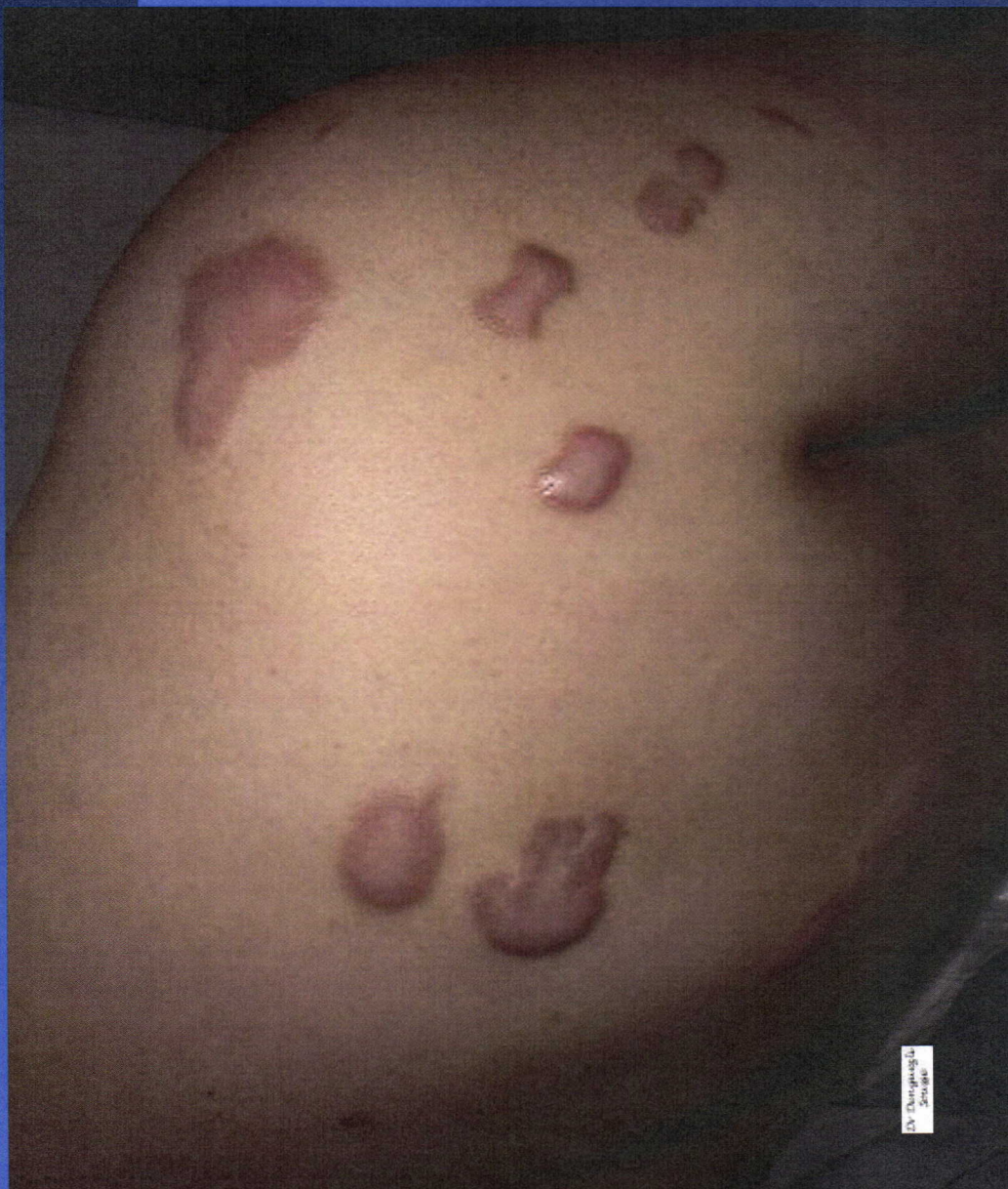

Dr. Chiranjit
20/10/20



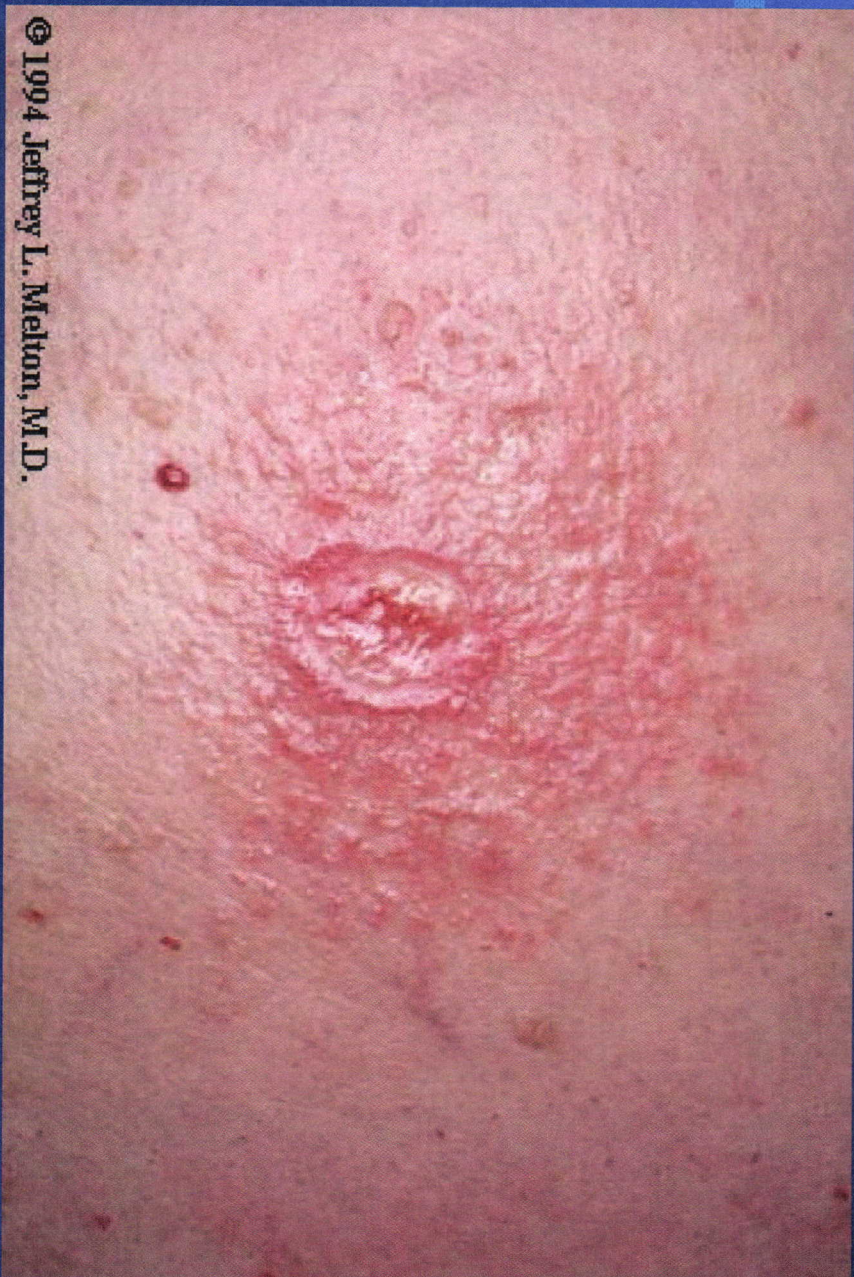

© 1994 Jeffrey L. Melton, M.D.





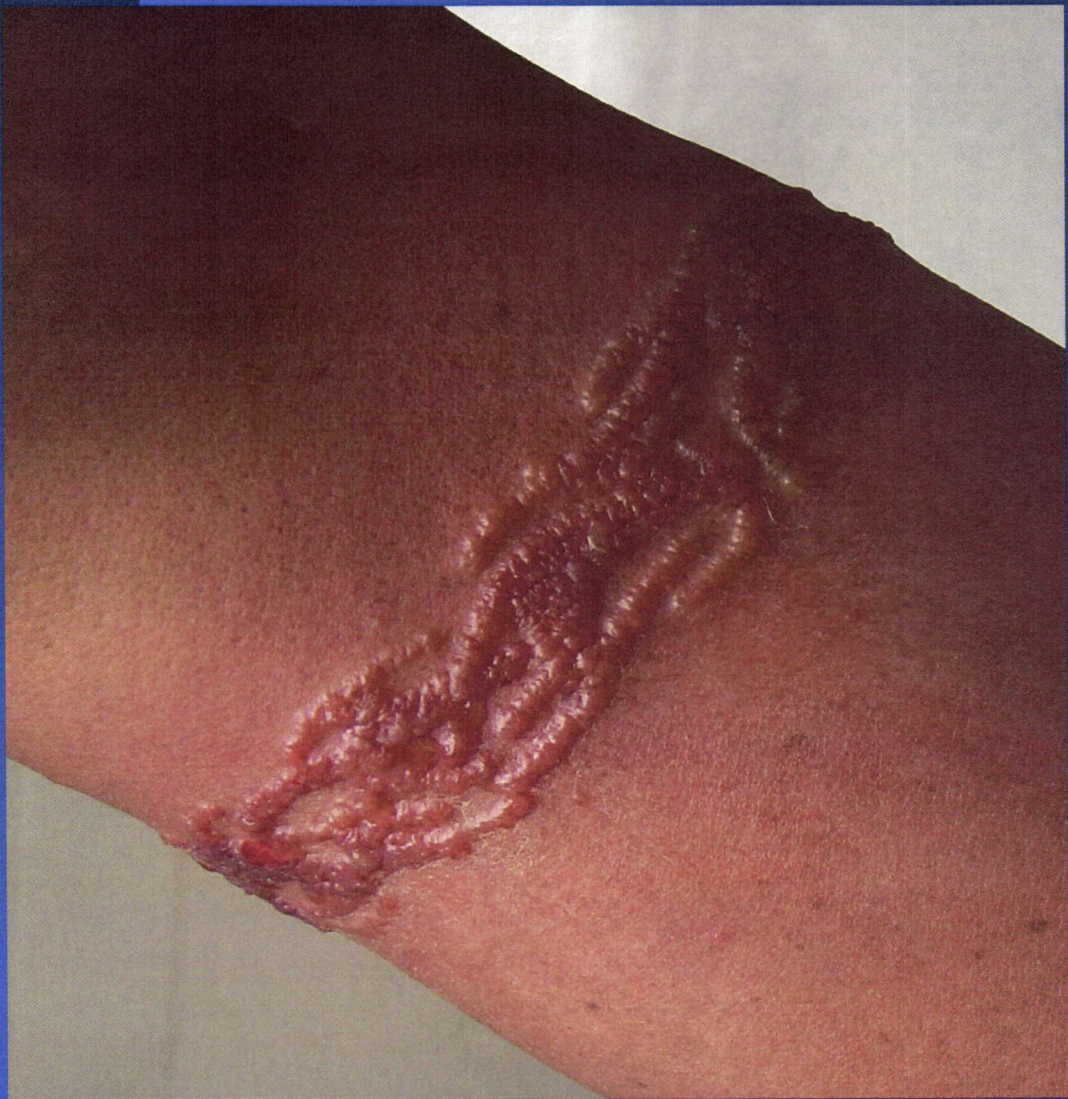

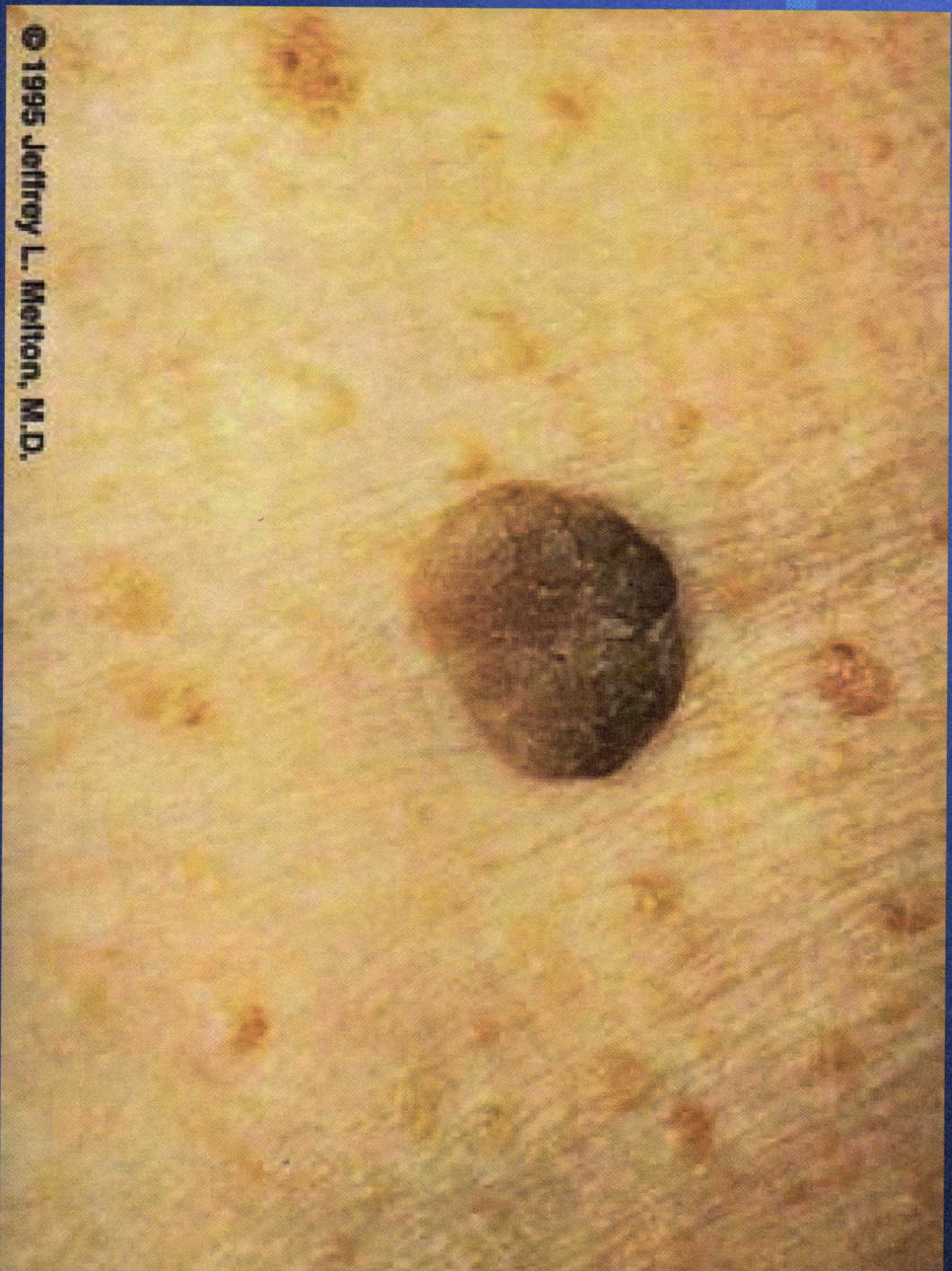

© 1995 Jeffrey L. Melton, M.D.



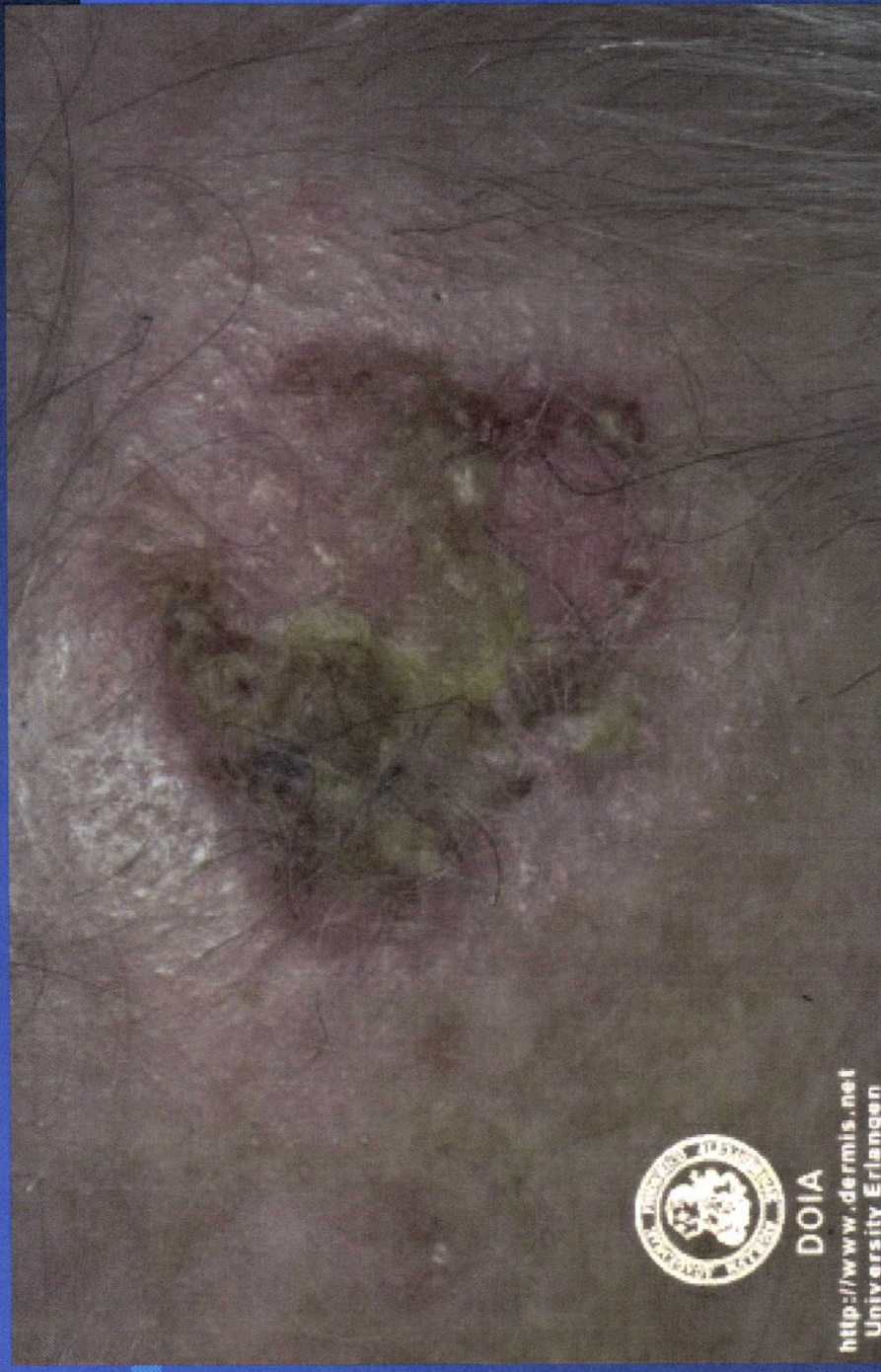

DOIA
<http://www.dermis.net>
University Erlangen



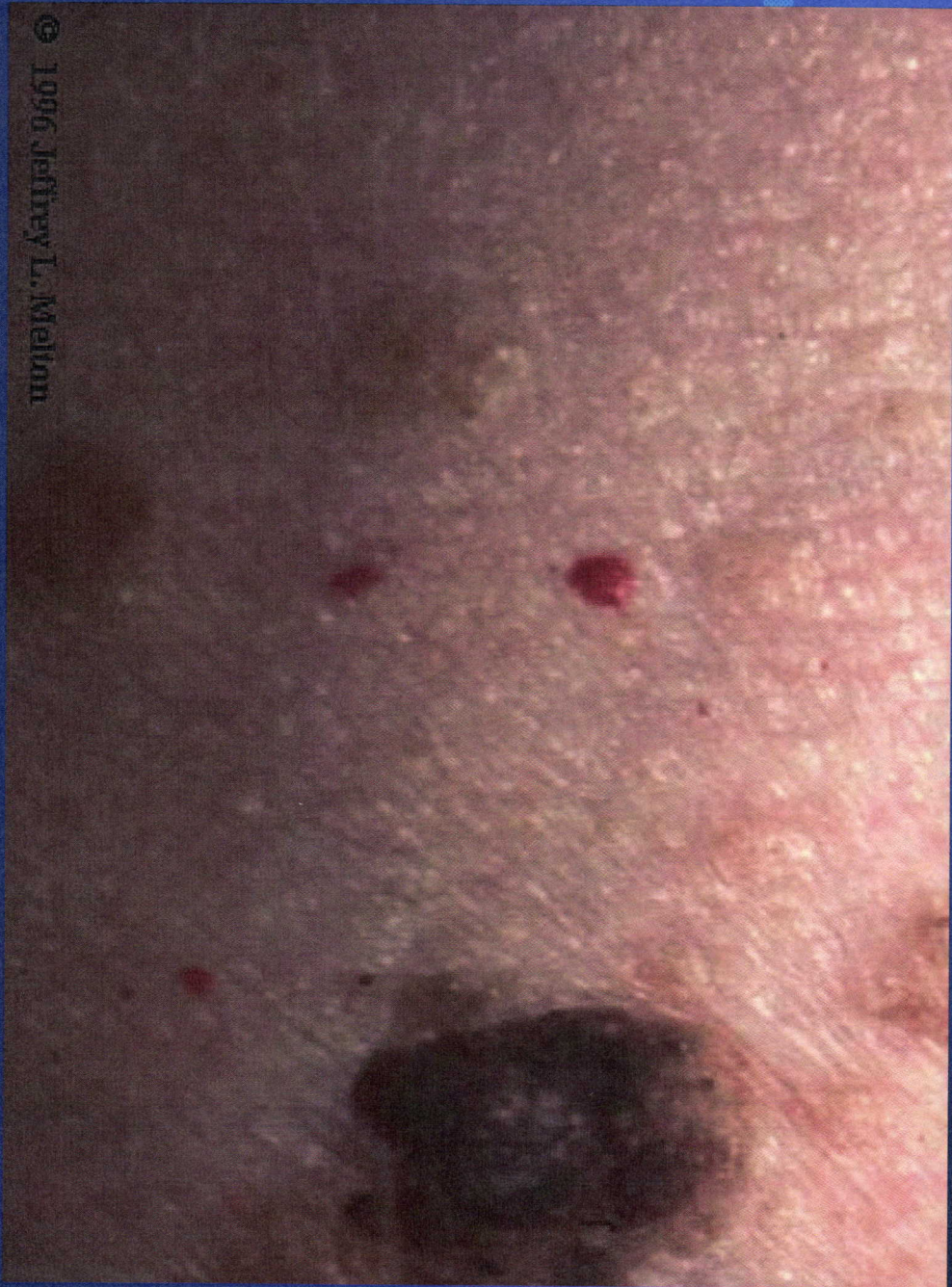

© 1996 Jeffrey L. Melton



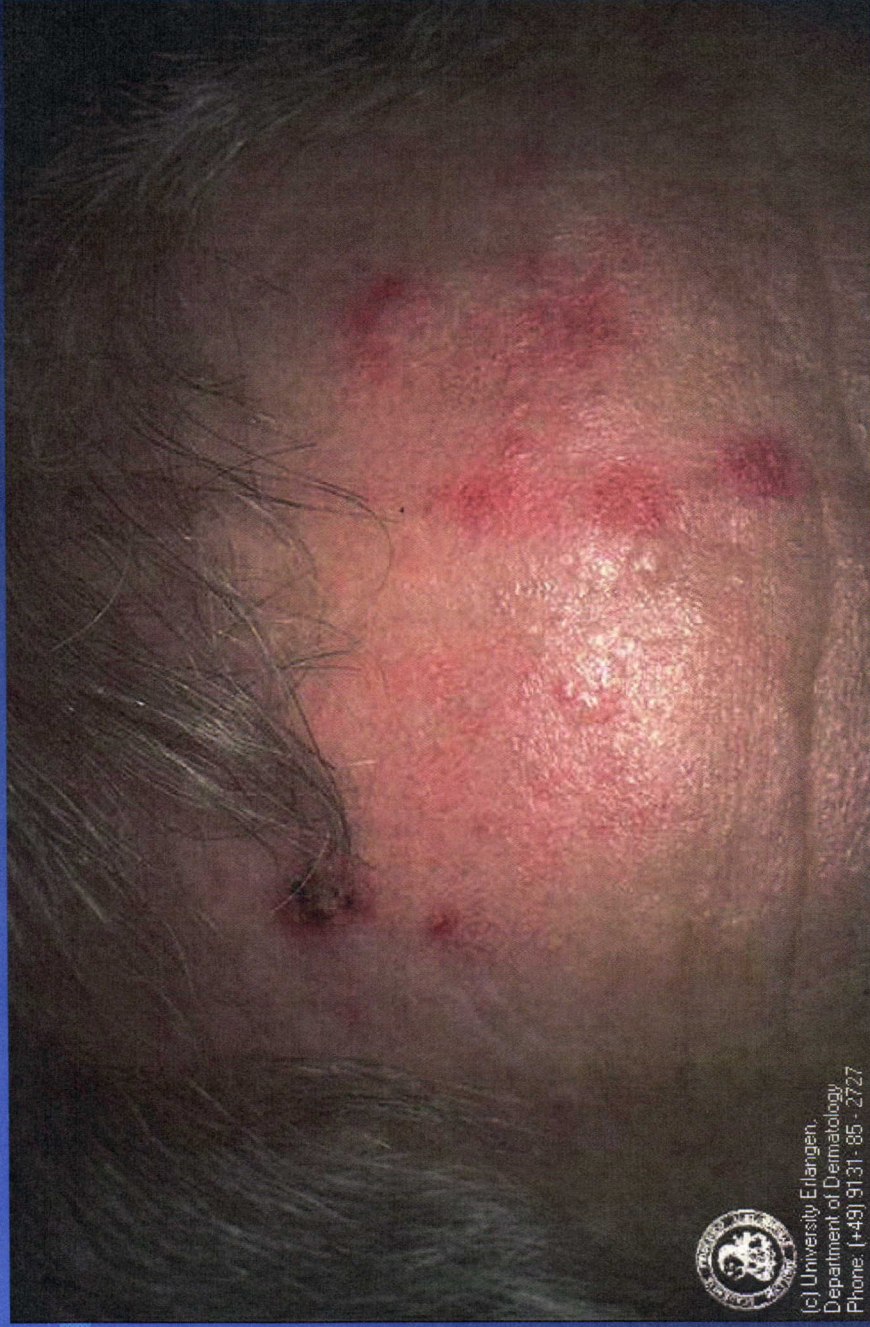

(c) University Erlangen,
Department of Dermatology,
Phone: (+49) 91 31-85-2727



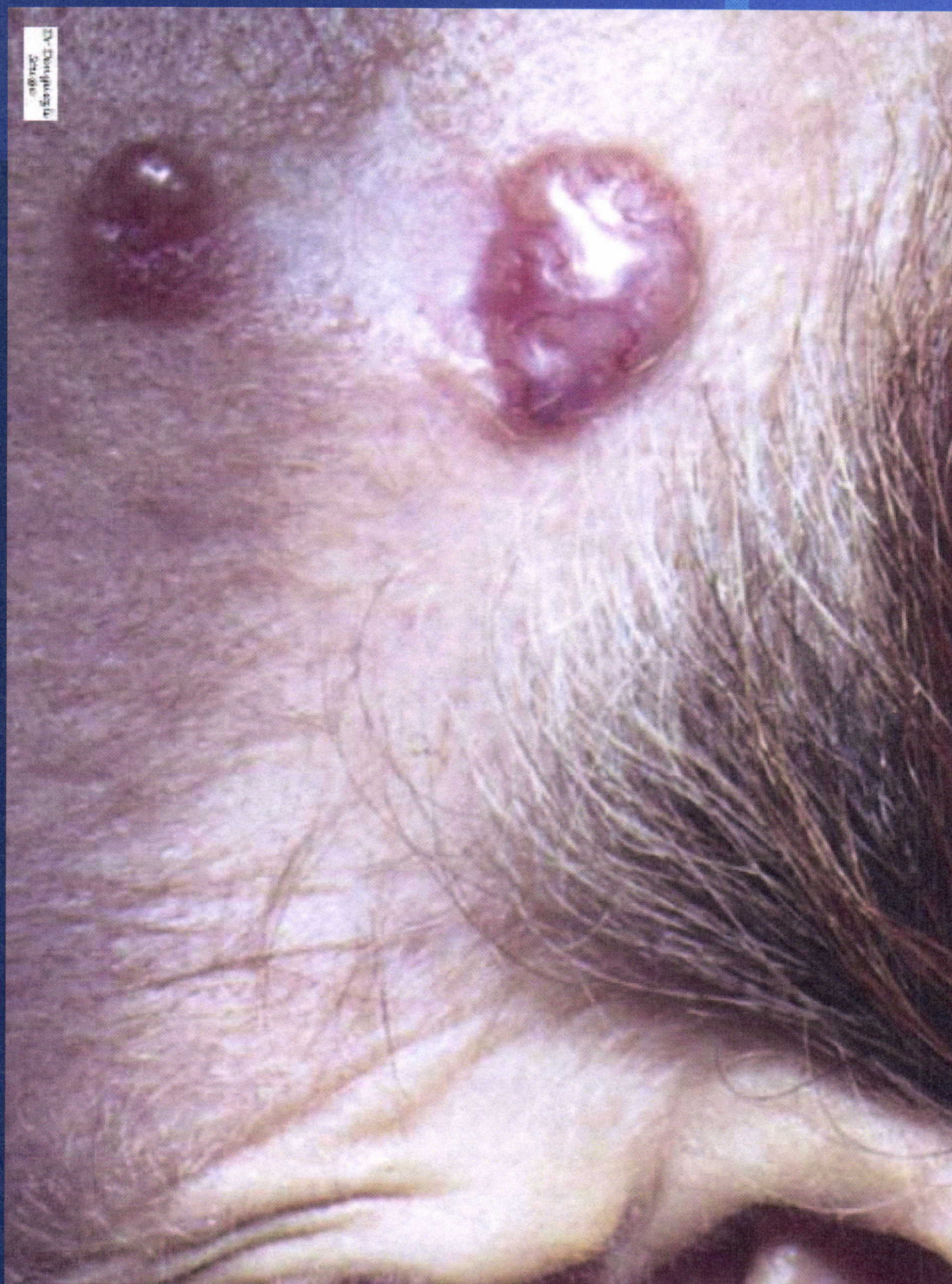

© 1997, Dermatology, University of Iowa



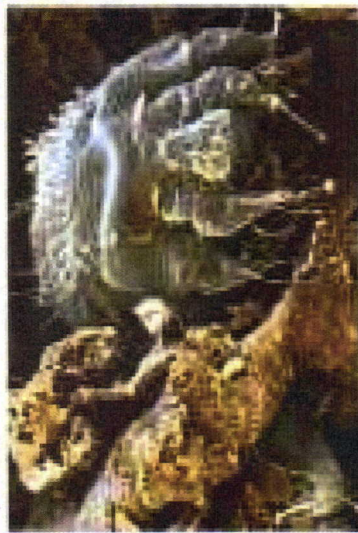

Electron micrograph of
scabies mite





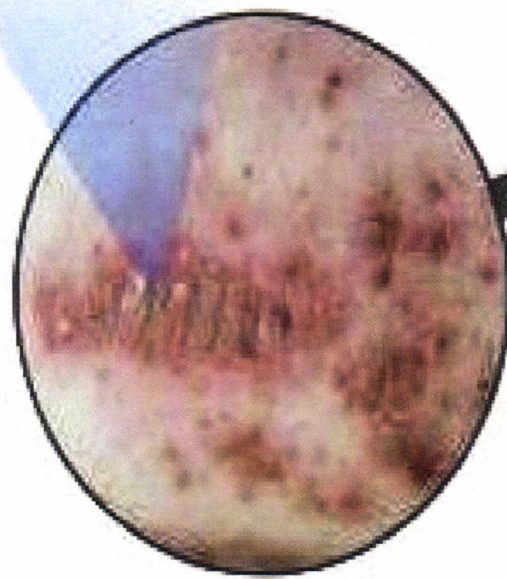

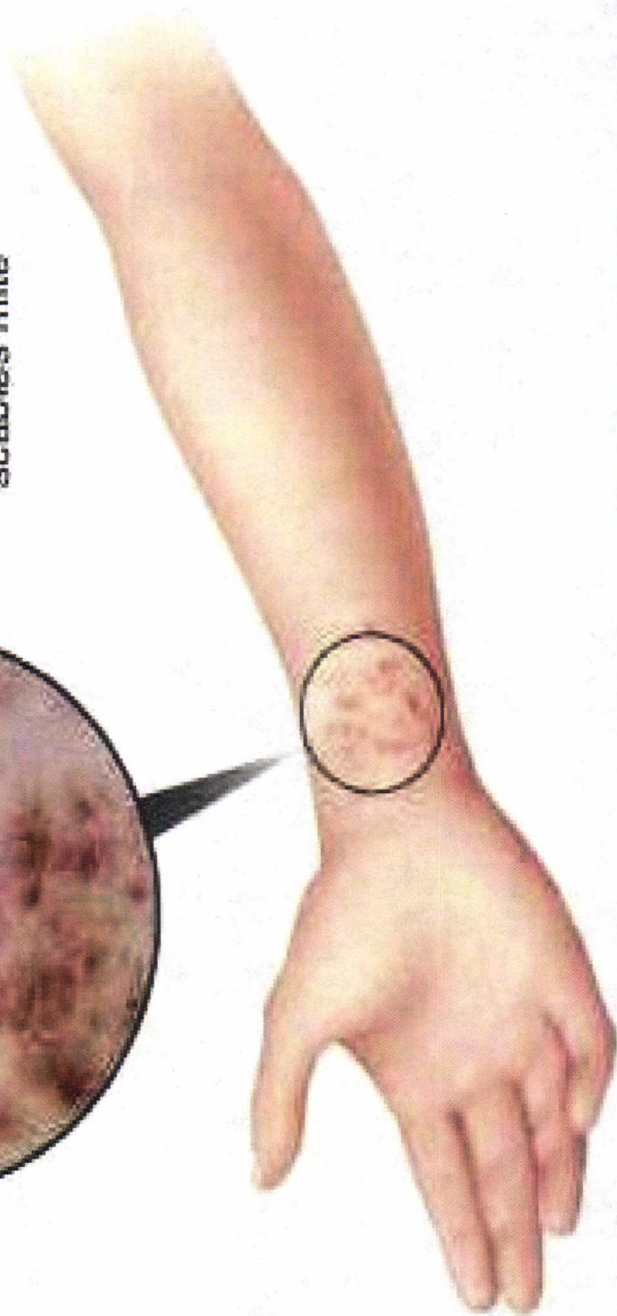

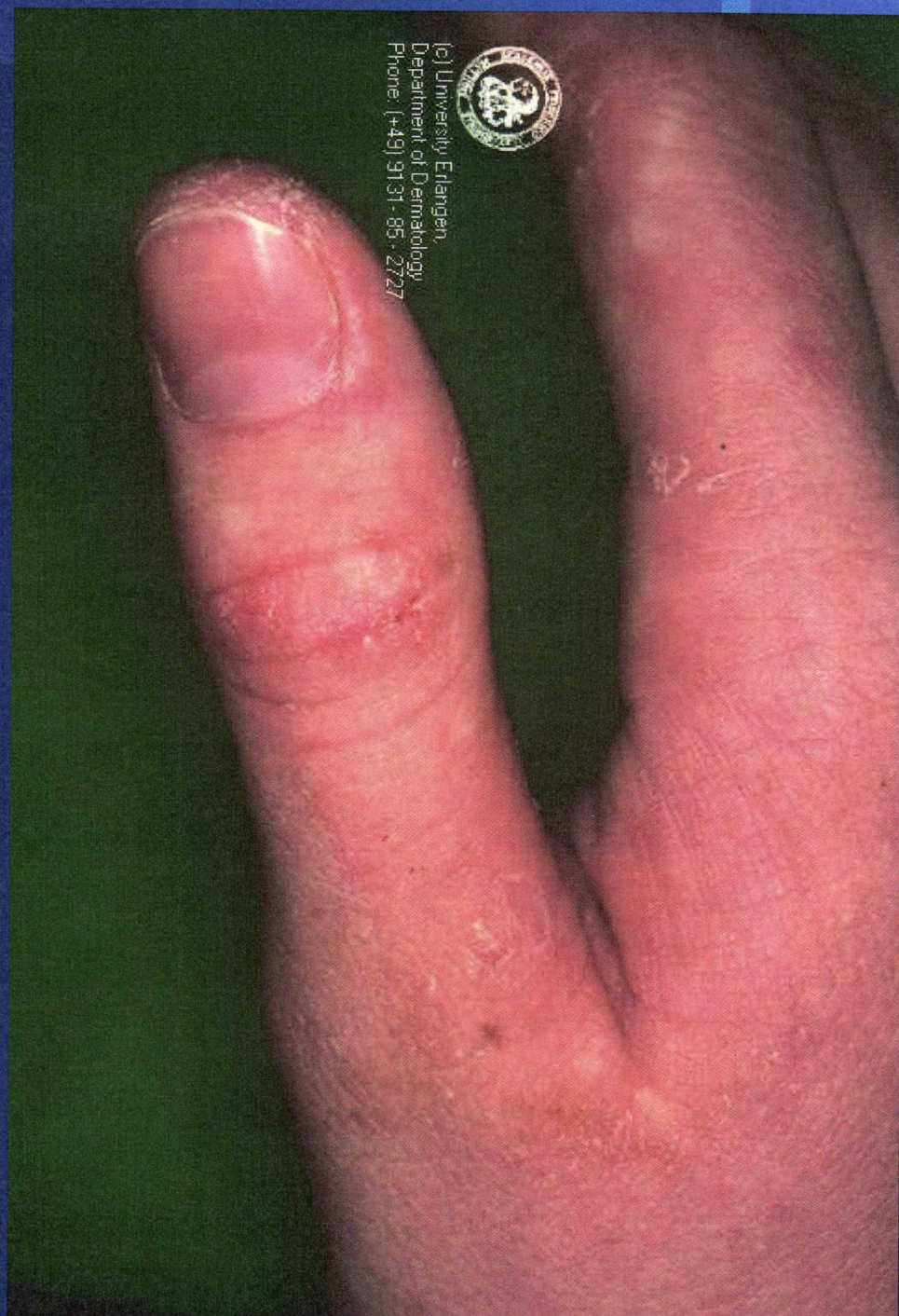

(c) University Erlangen,
Department of Dermatology,
Phone: (+49) 9131-85-2727



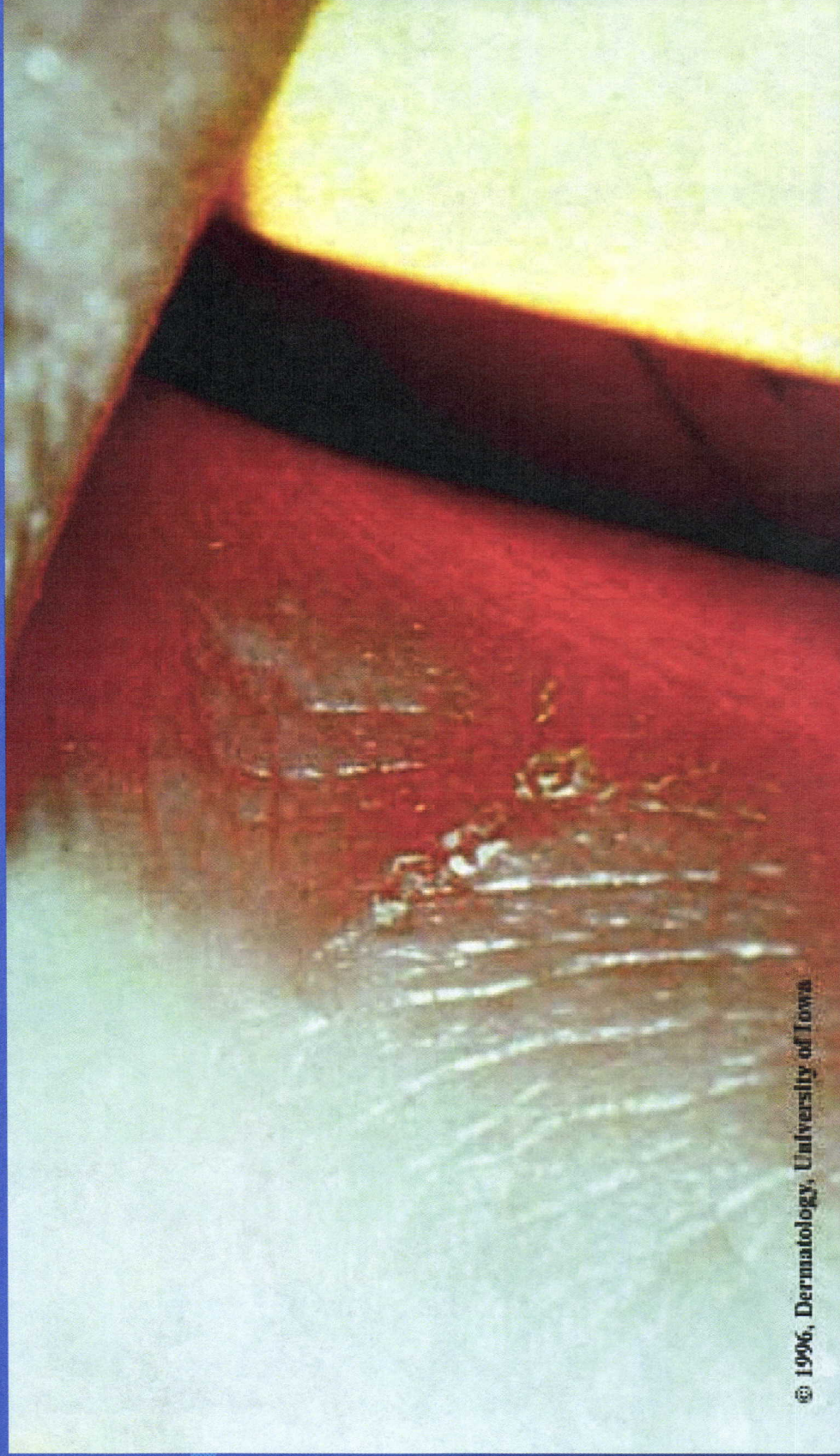

© 1996, Dermatology, University of Iowa



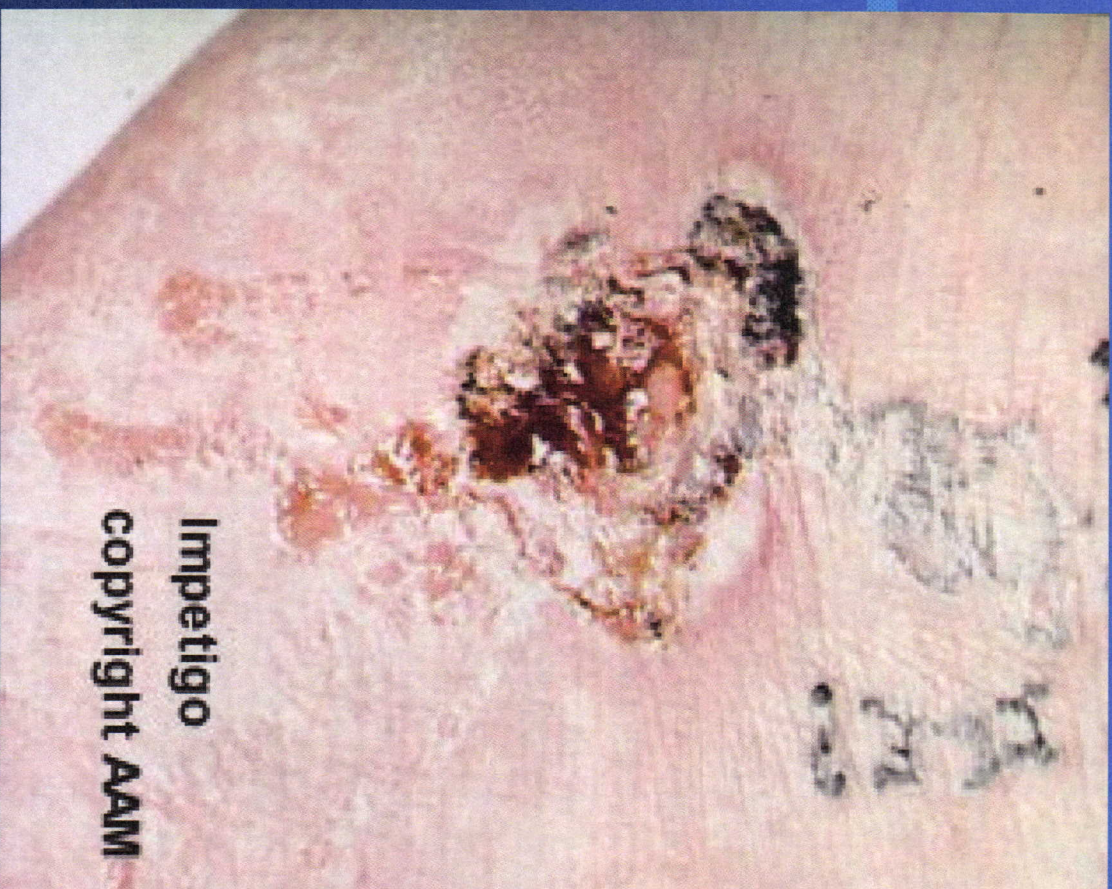

Impetigo
copyright AAM

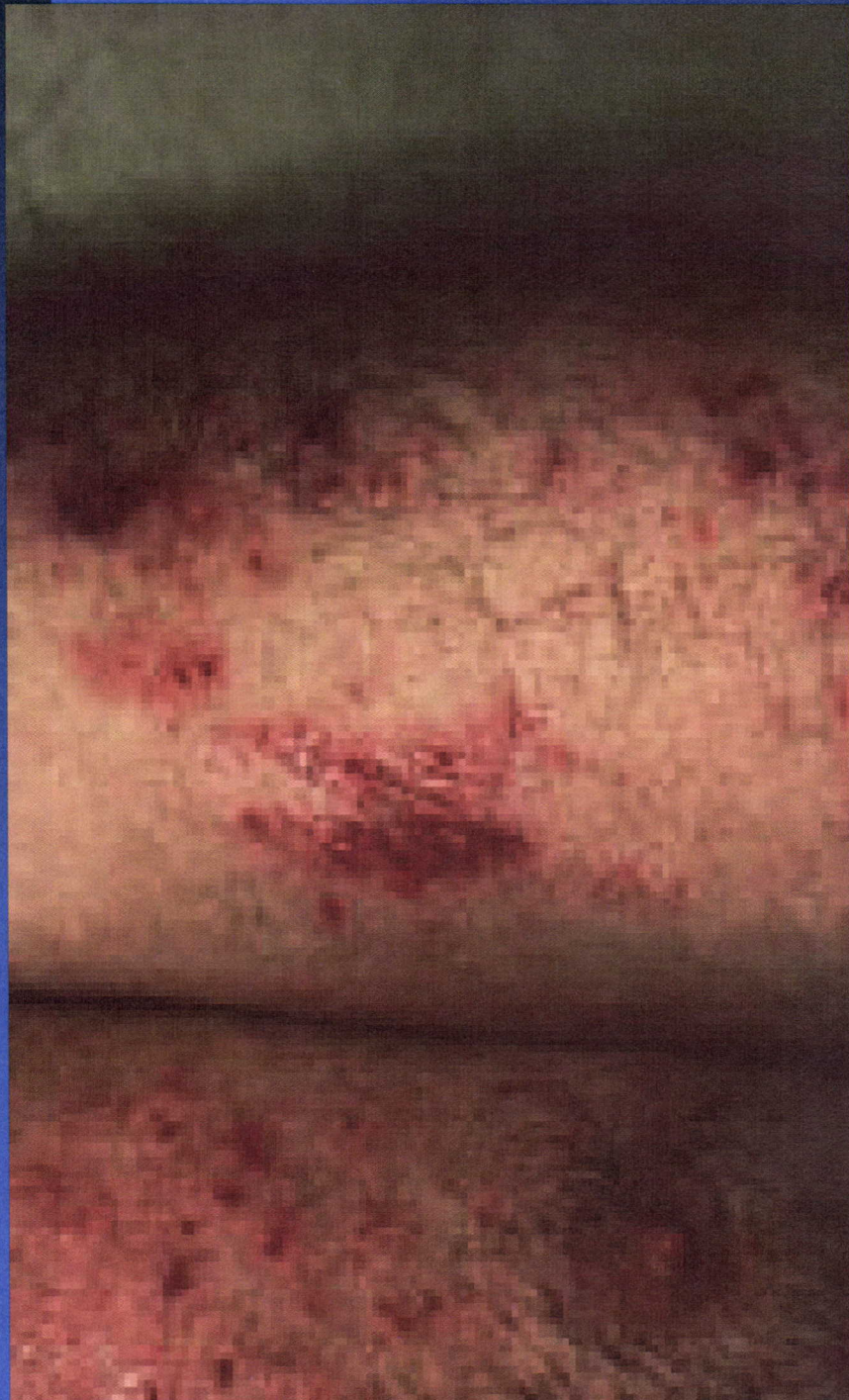

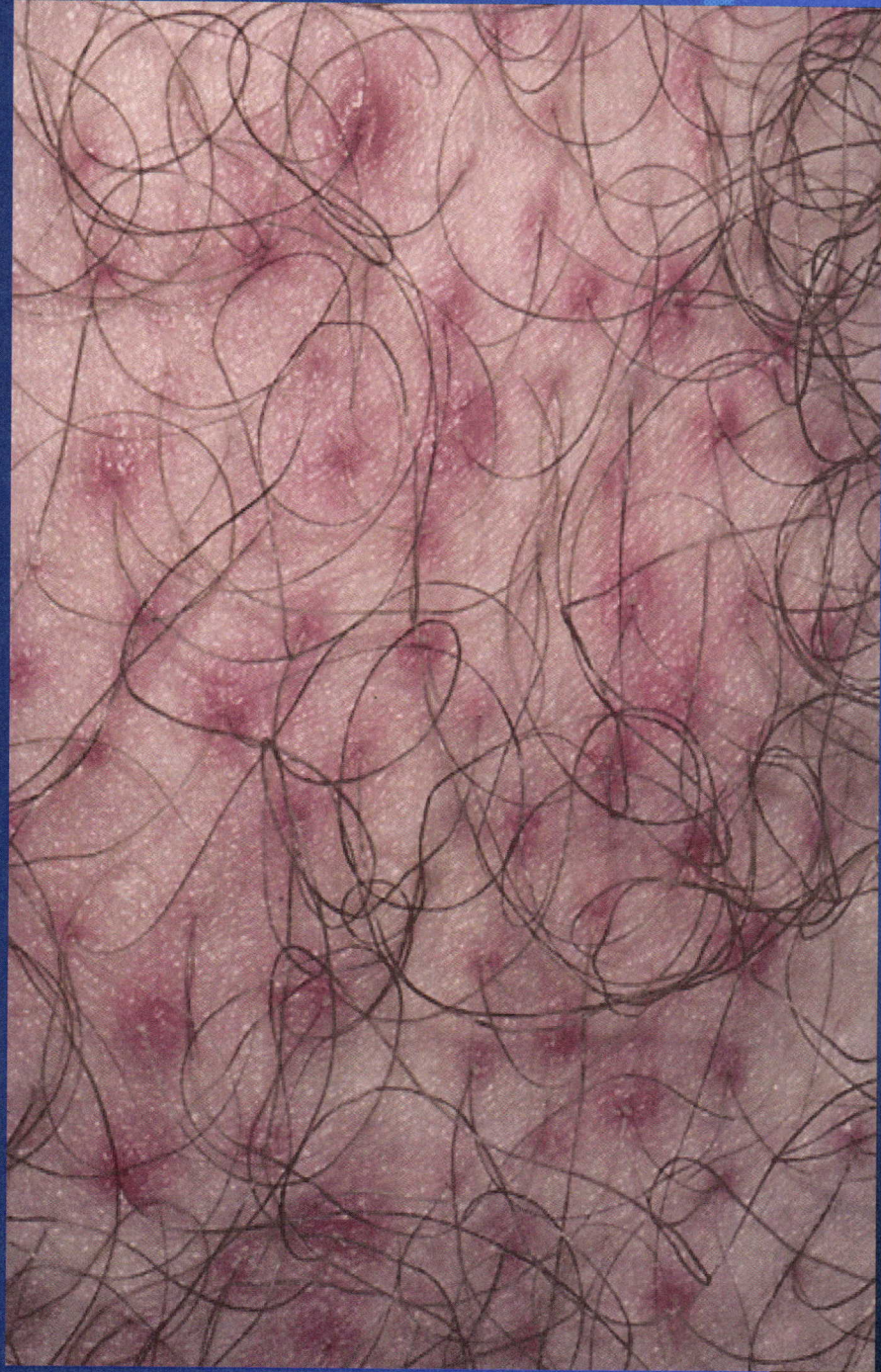

© Jere Mammino, D.O.







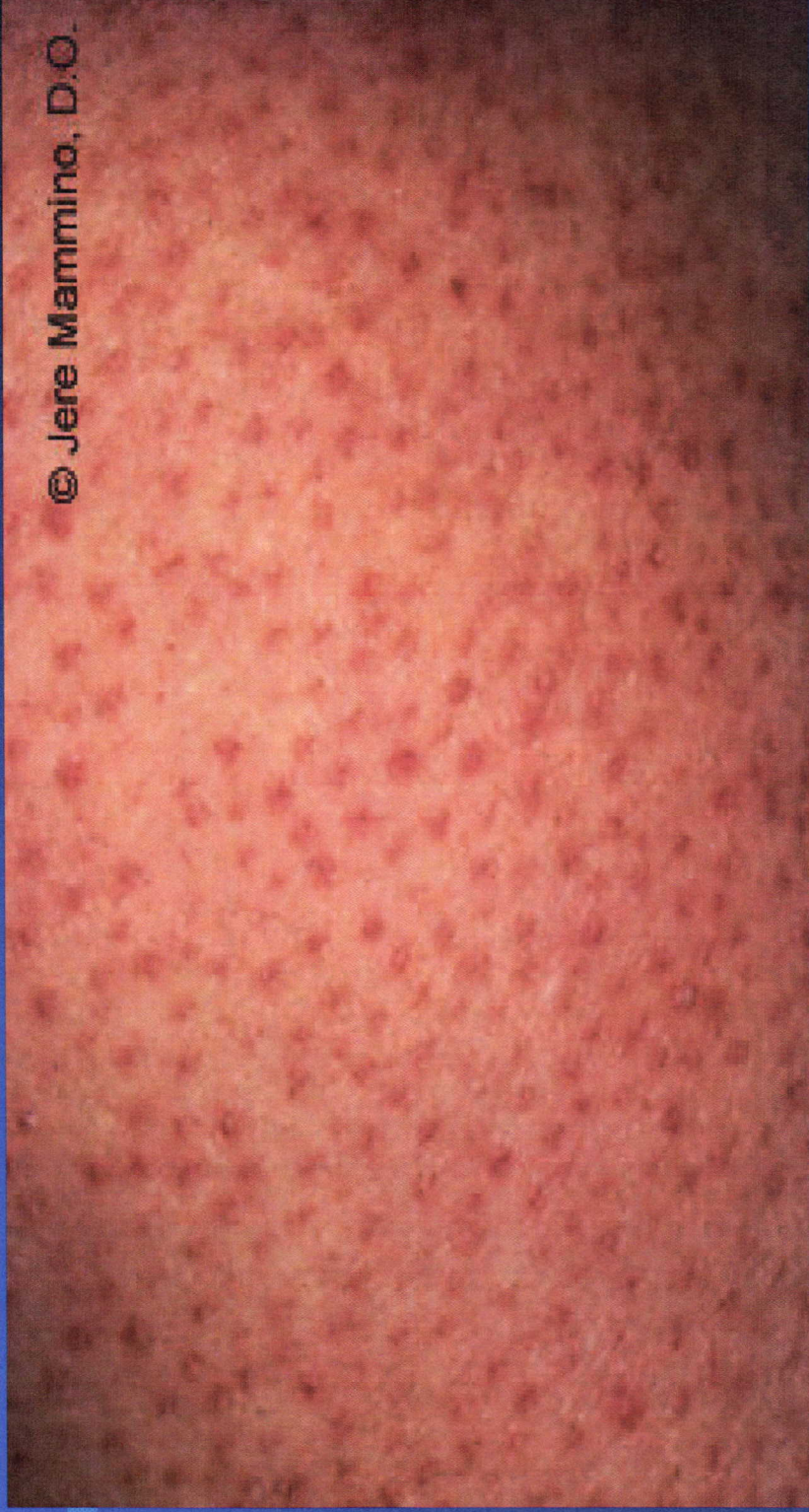

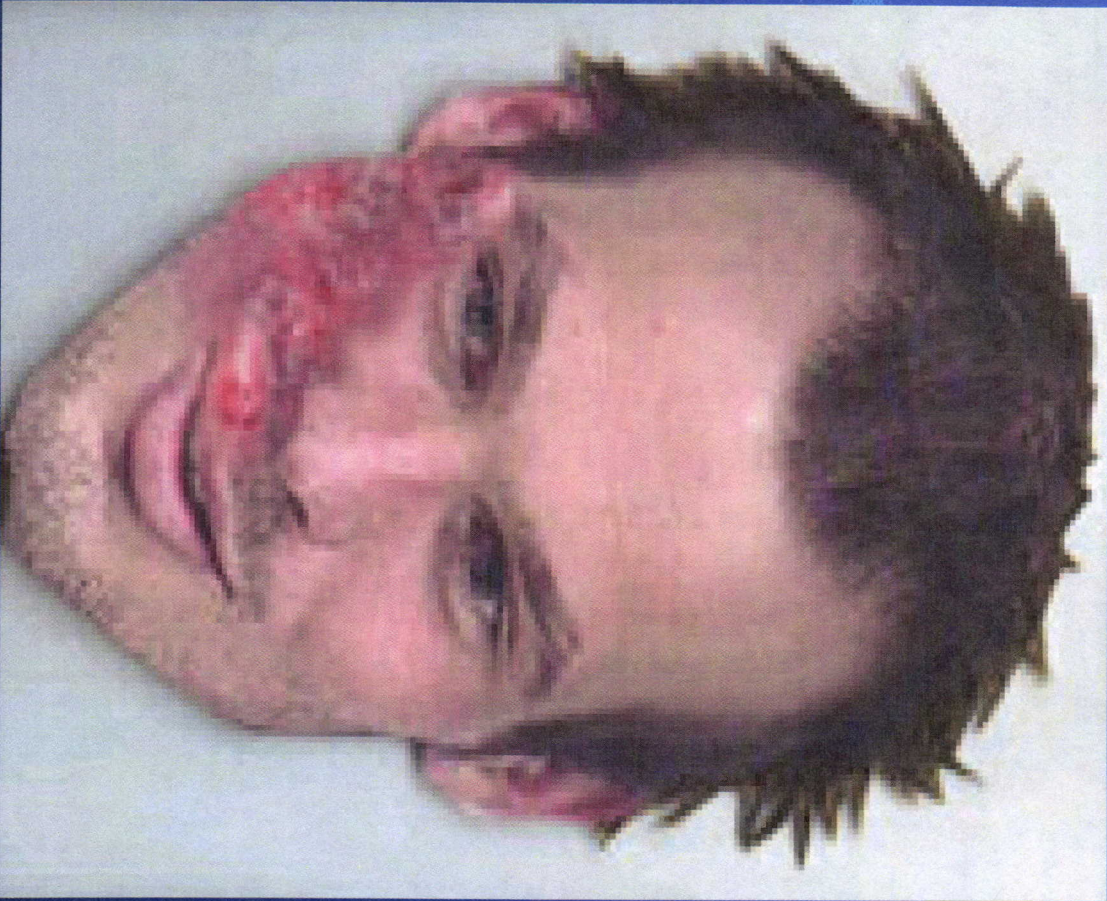

Koebner phenomenon in green tattoo
copyright AAM

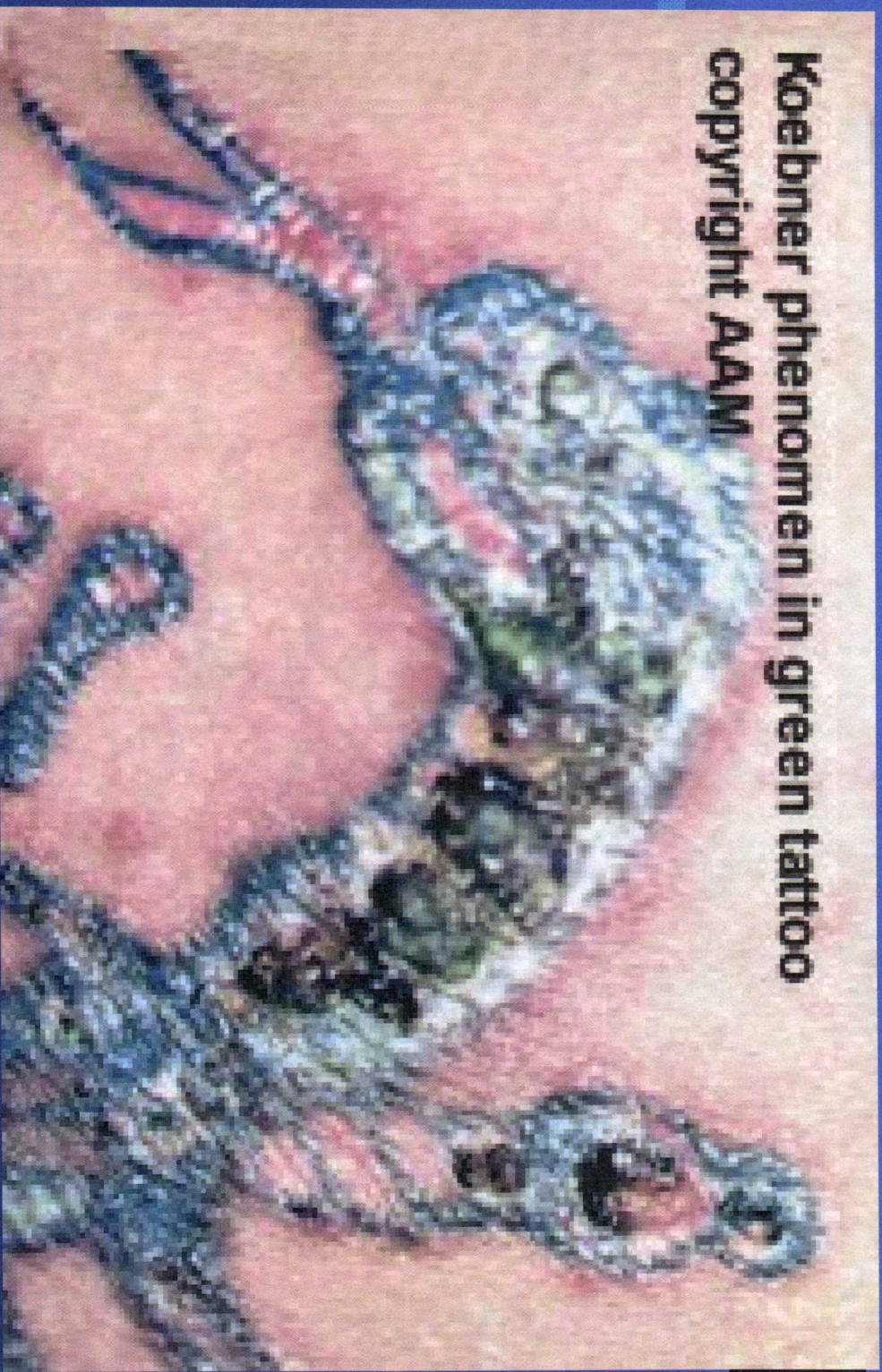

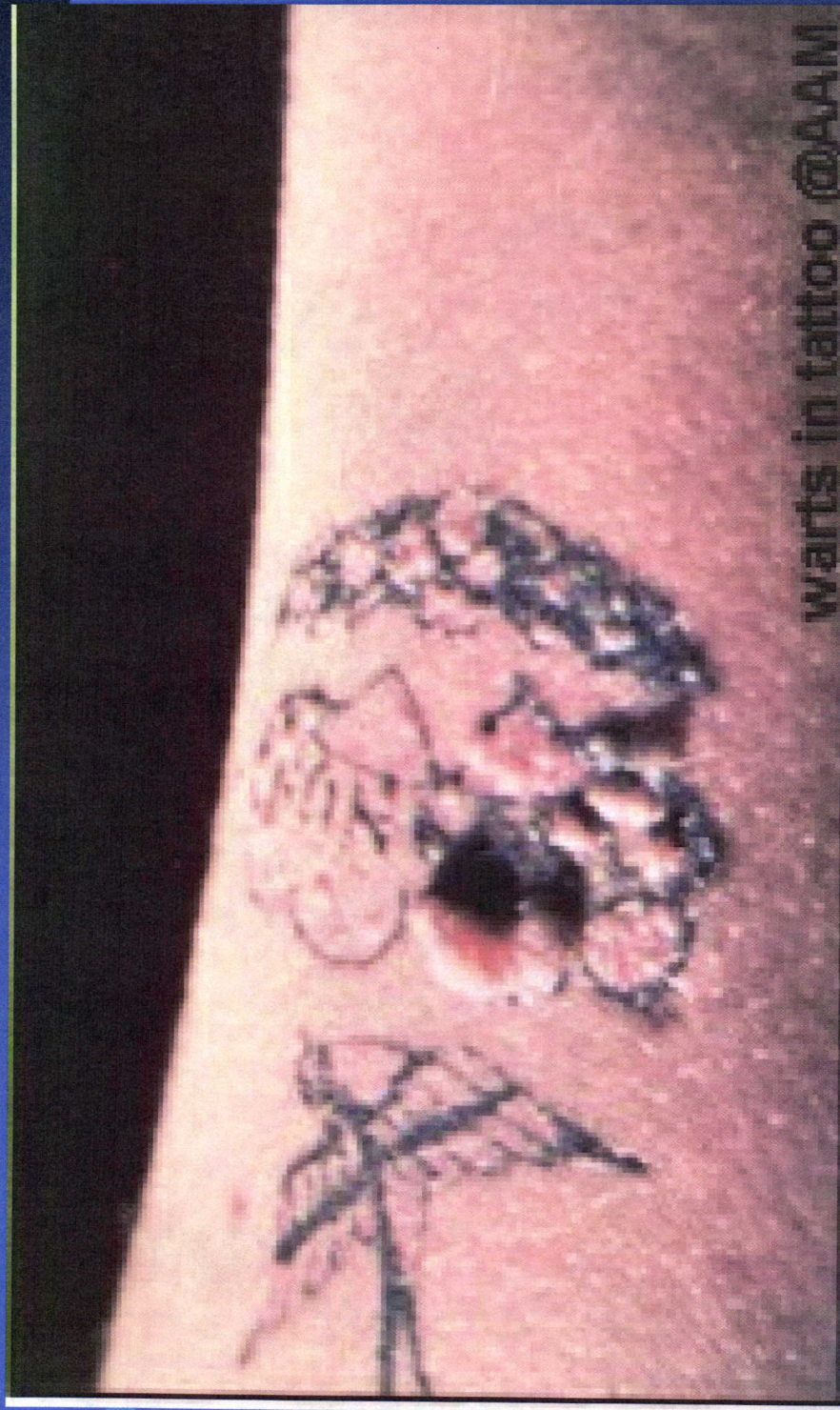

warts in tattoo @AAM

photoallergic reaction to red
cadmium selenide copyright AAM







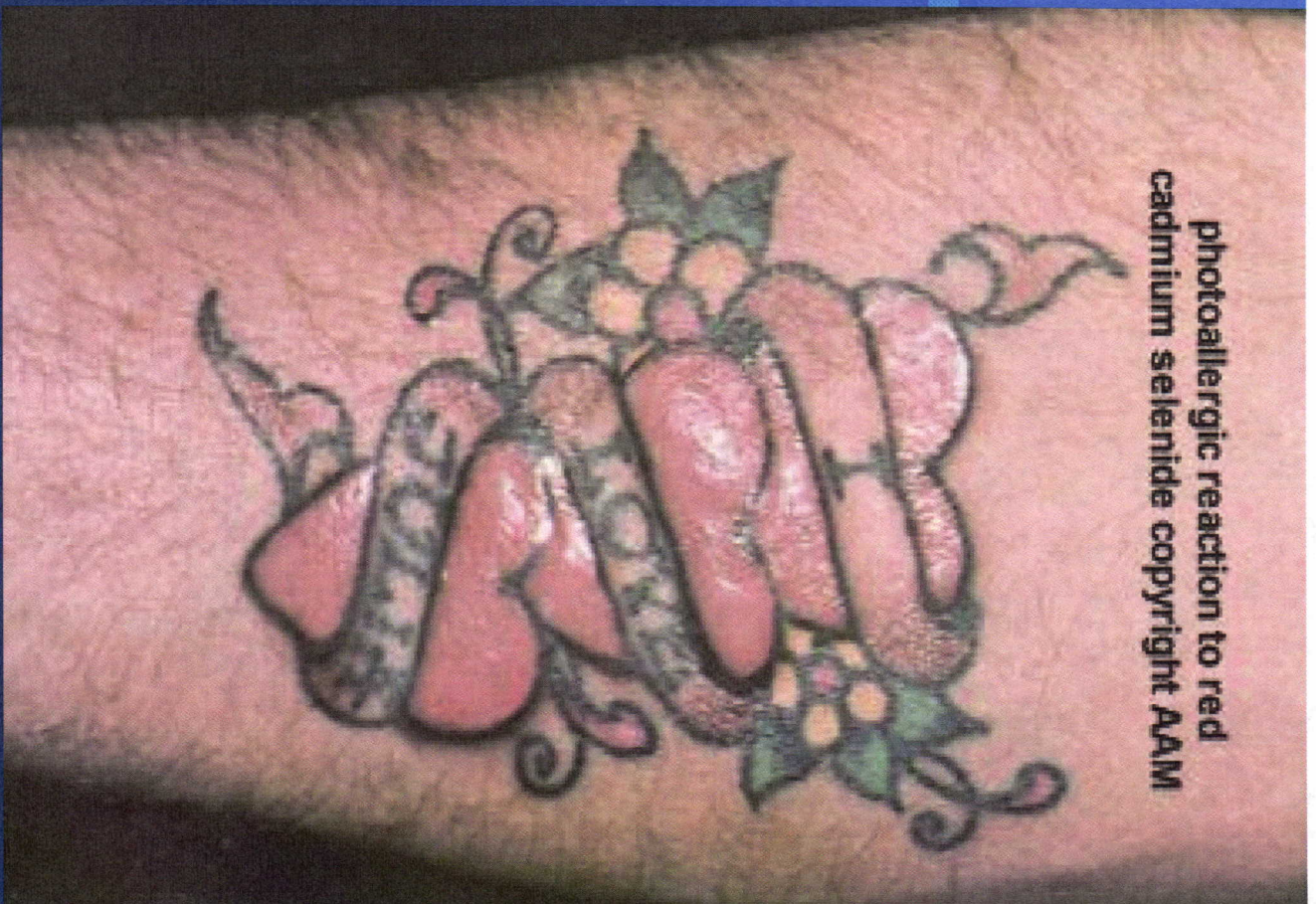

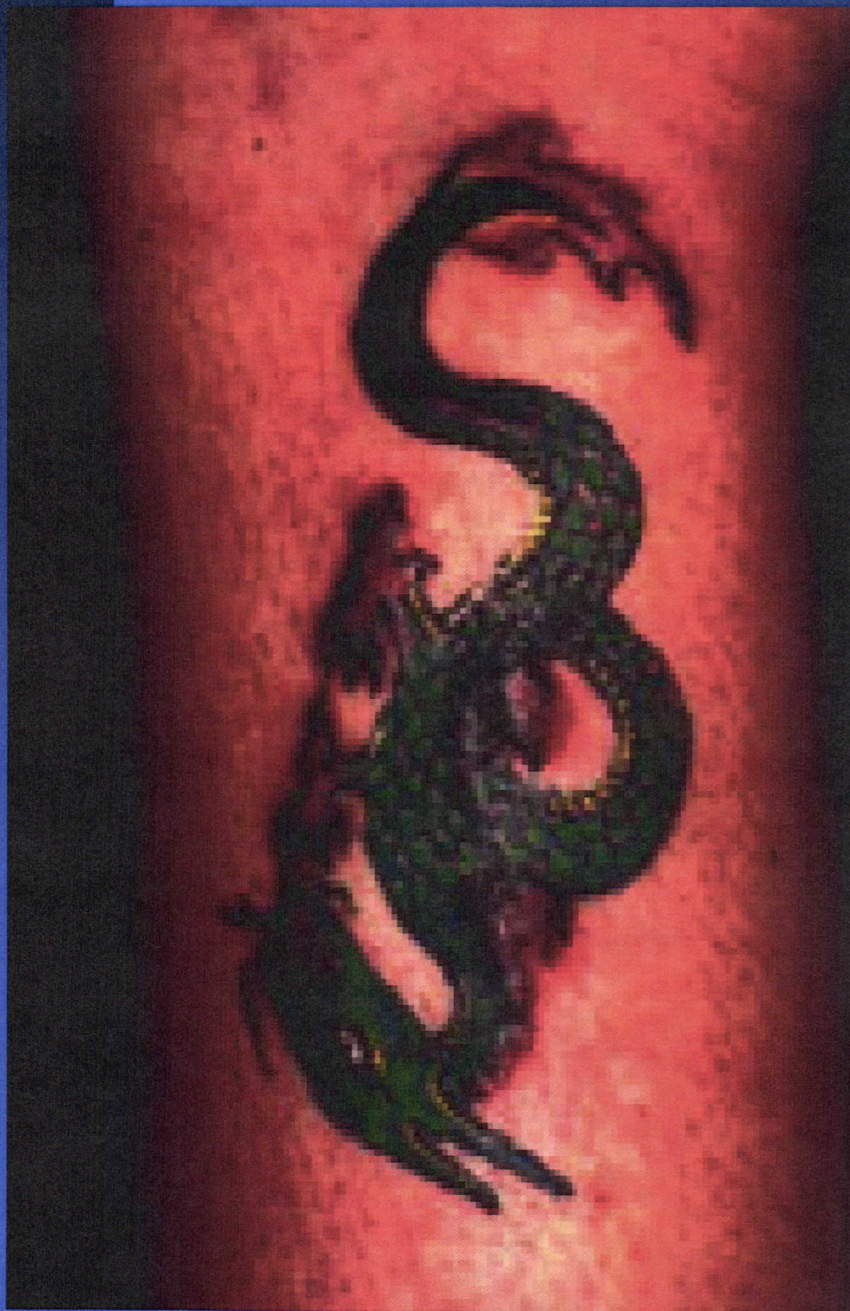

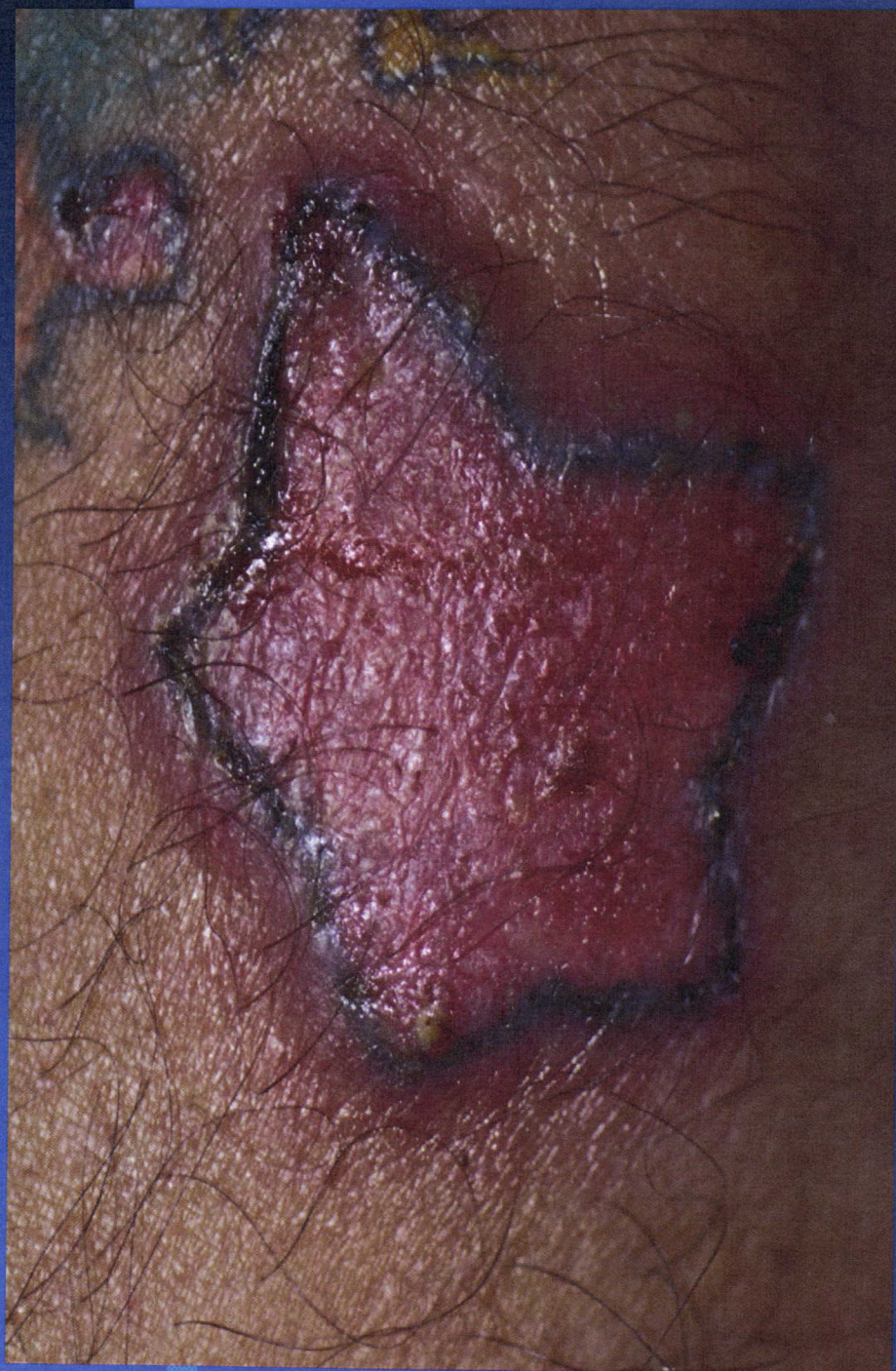

photoallergic
reaction to
yellow
cadmium
sulfide
copyright
AAM





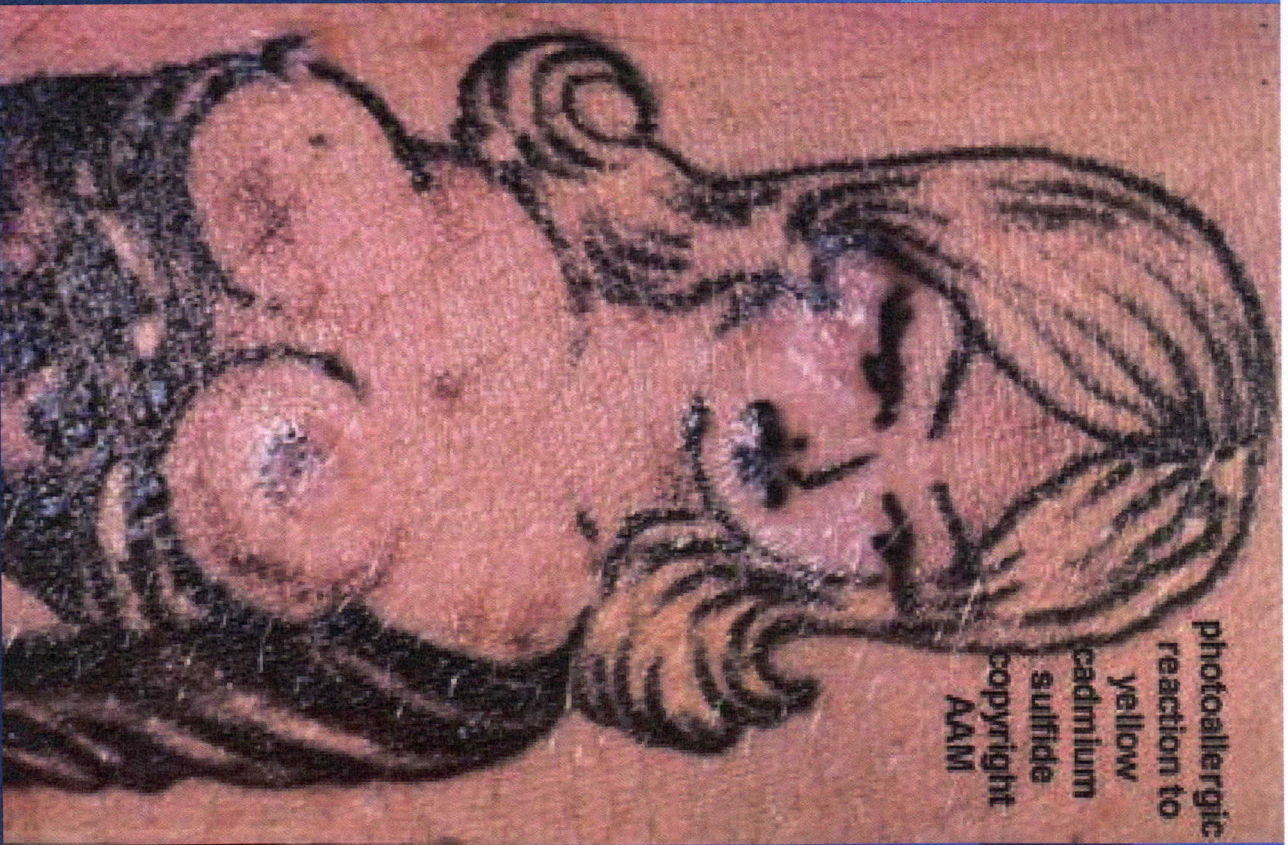

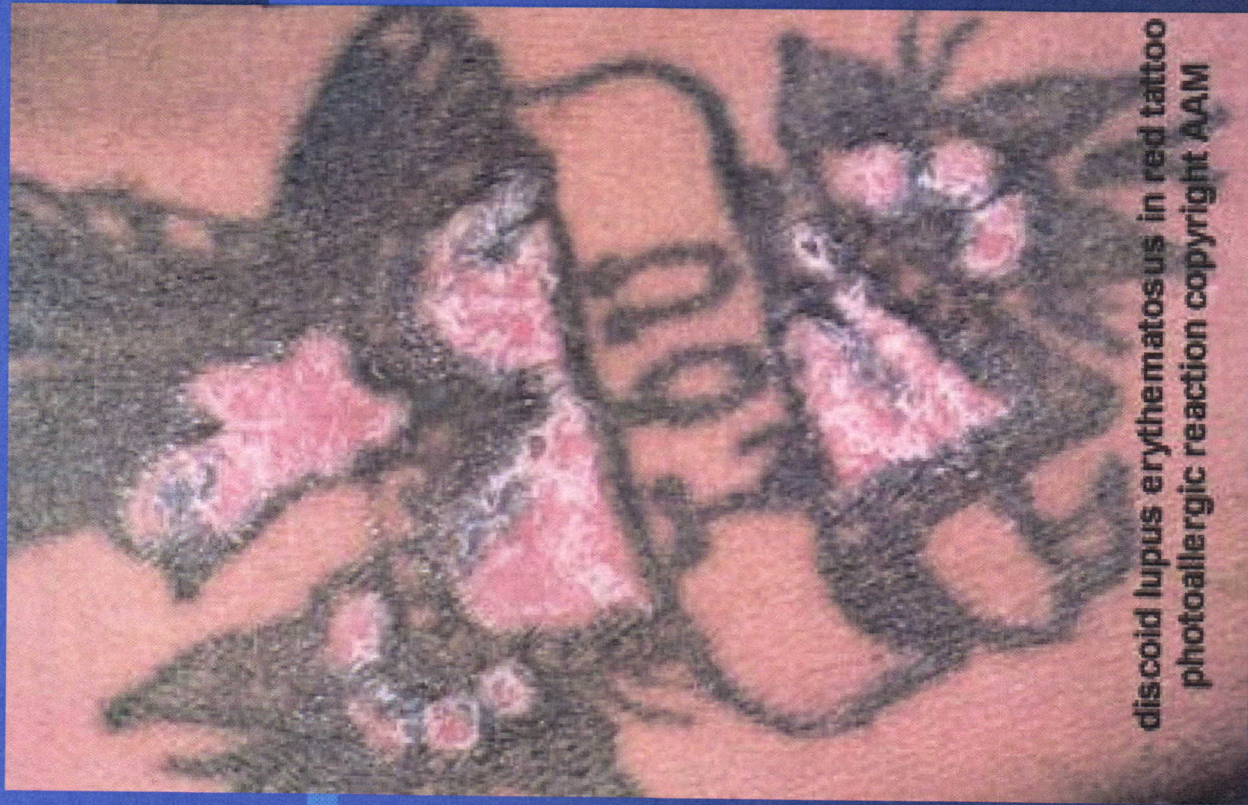

discoid lupus erythematosus in red tattoo
photoallergic reaction copyright AAM

green granuloma copyright AAM



104

THE JAMES EARL RAY FOUNDATION
Copyright 1994

9

post liner of black cotton
removed
copyright AAAA